



IMAGERIE DES CANCERS BUCCO-PHARYNGO- LARYNGÉS

Daniela Argatu Loïc Gaillandre

La Madeleine, le 08 Octobre 2015



OROPHARYNX

VISCÉRAL GLOTTE

PÉRI-VERTÉBRAL

ARYTÉNOÏDE

SALIVAIRE

AMYGDALE

EPIGLOTTE

HYPOPHARYNX

SINUS PIRIFORME

MASTICATEURS

PARA-PHARYNGÉS

TONSILLE

RETRO-PHARYNGÉ

CERVICAUX
POSTÉRIEURS

CRICOÏDE

VASCULAIRES

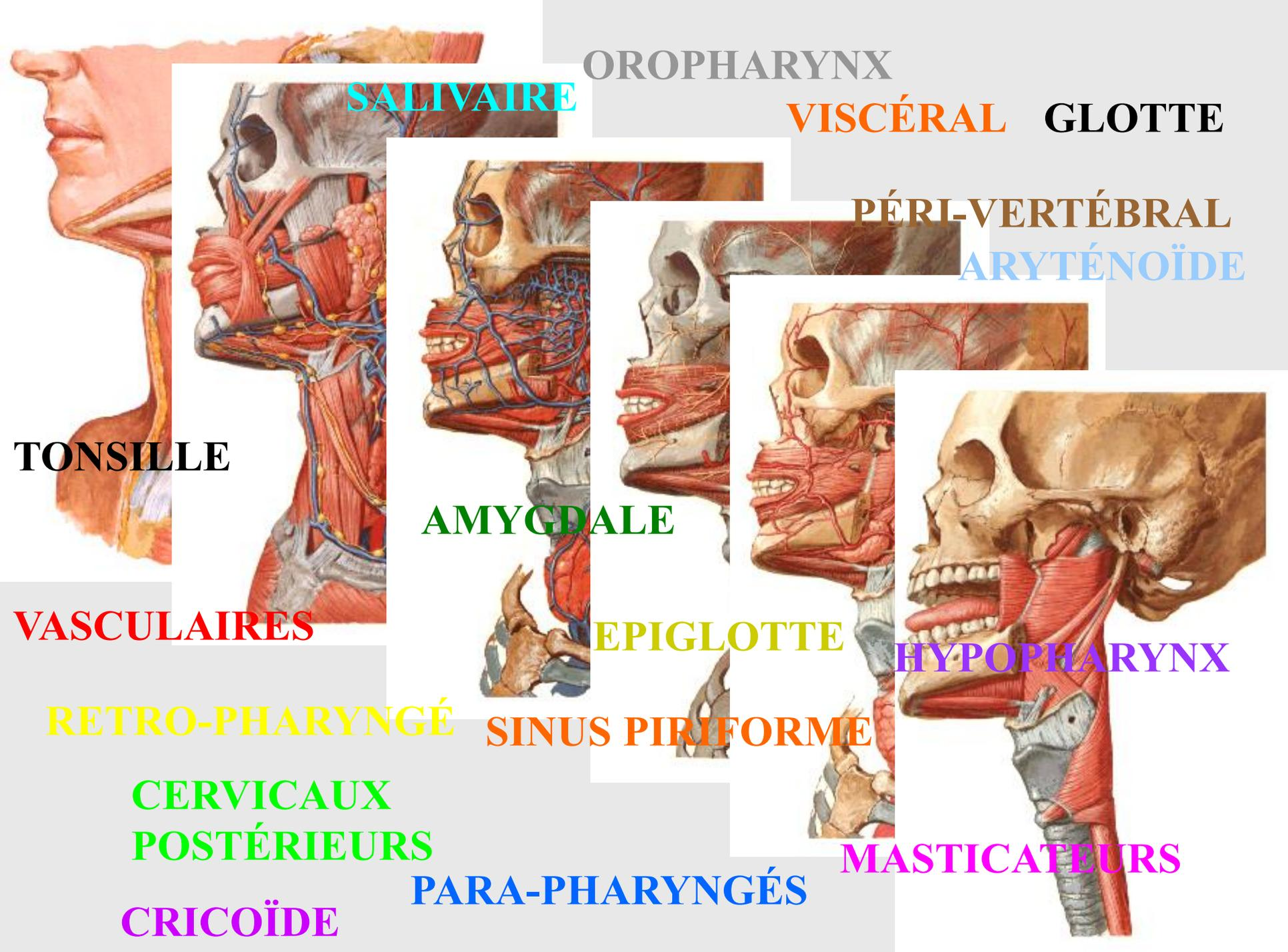

Espace viscéral

- Cavité orale
- Naso,
Oro,
Hypo-pharynx
- Larynx



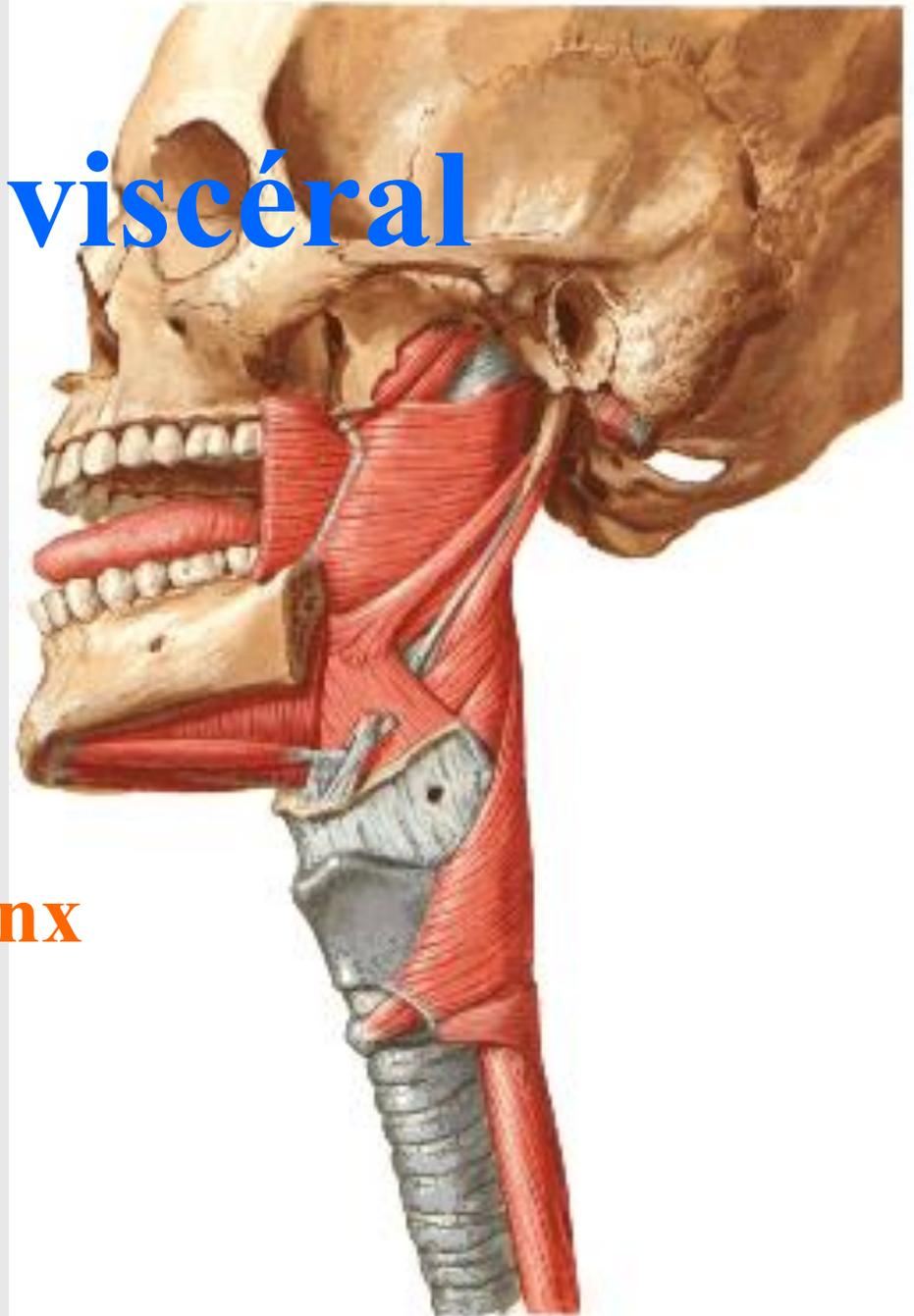

Cavité orale



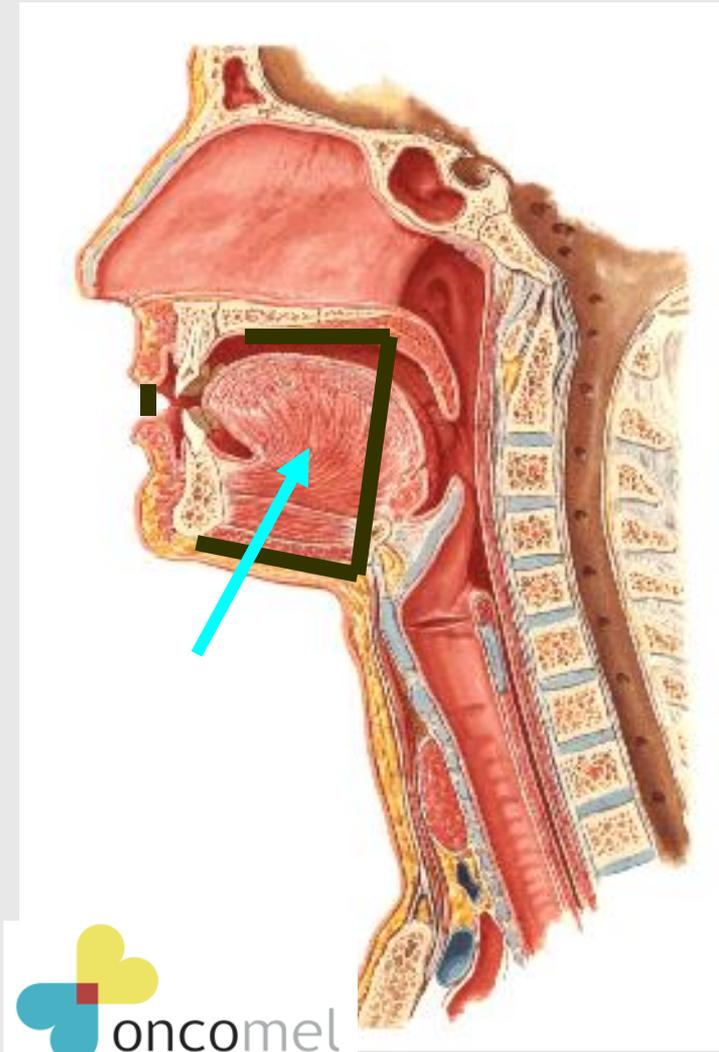

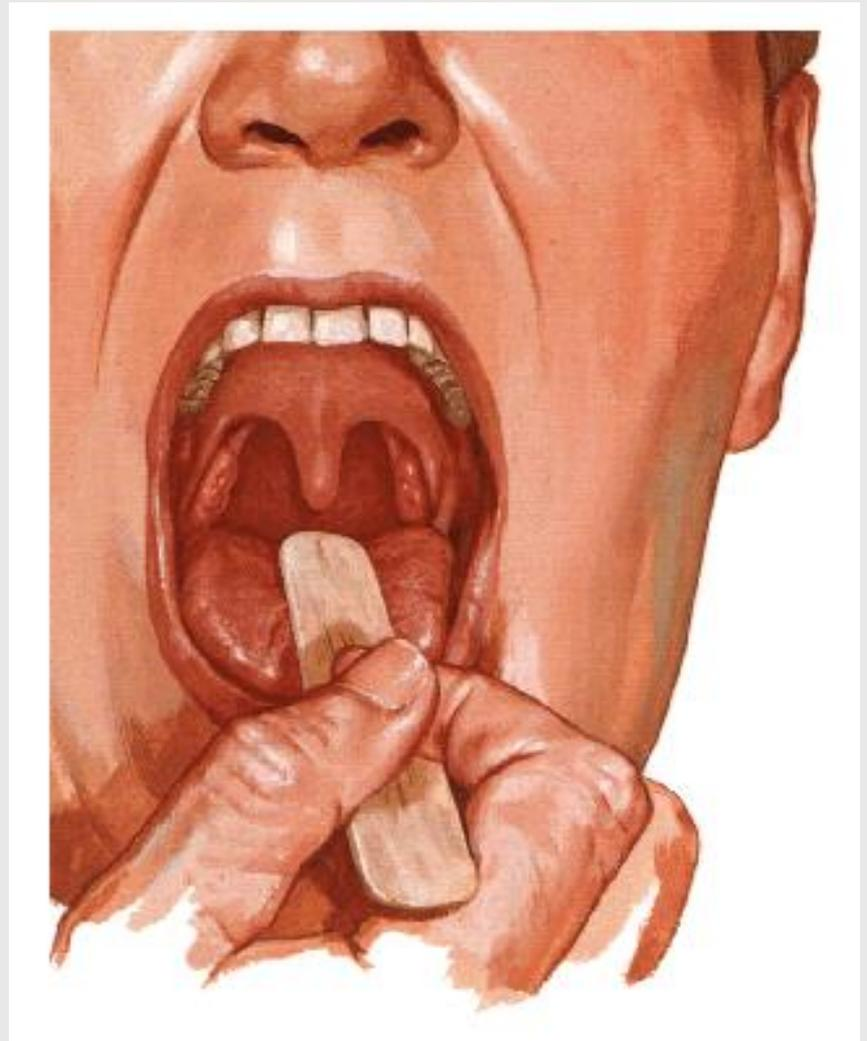

Naso-pharynx ou Cavum



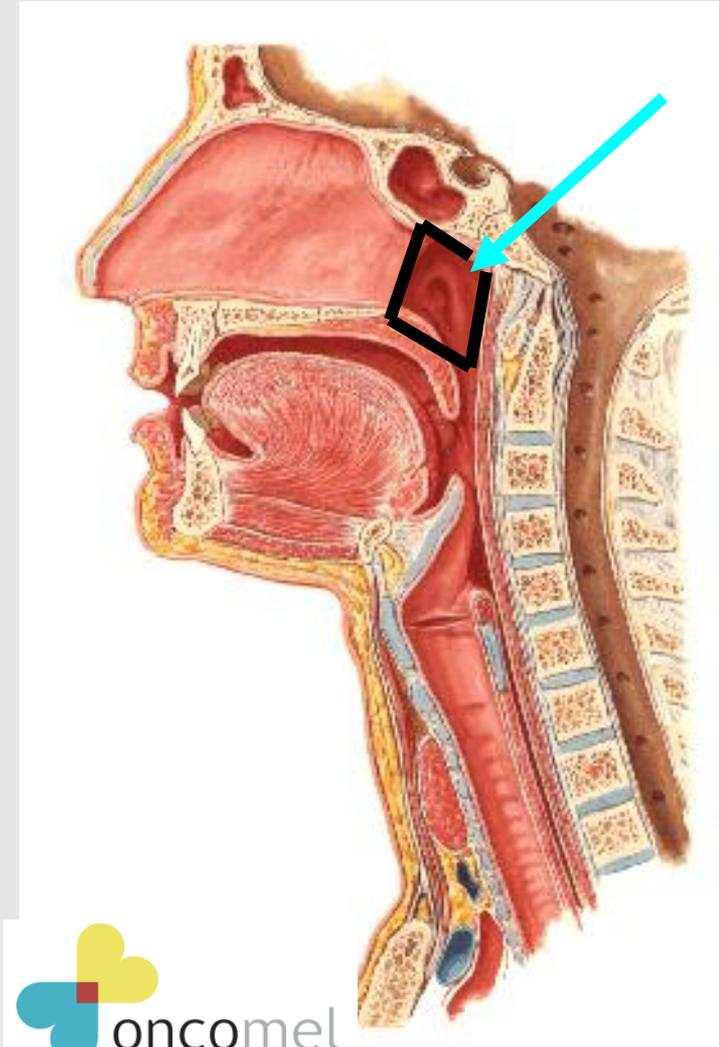

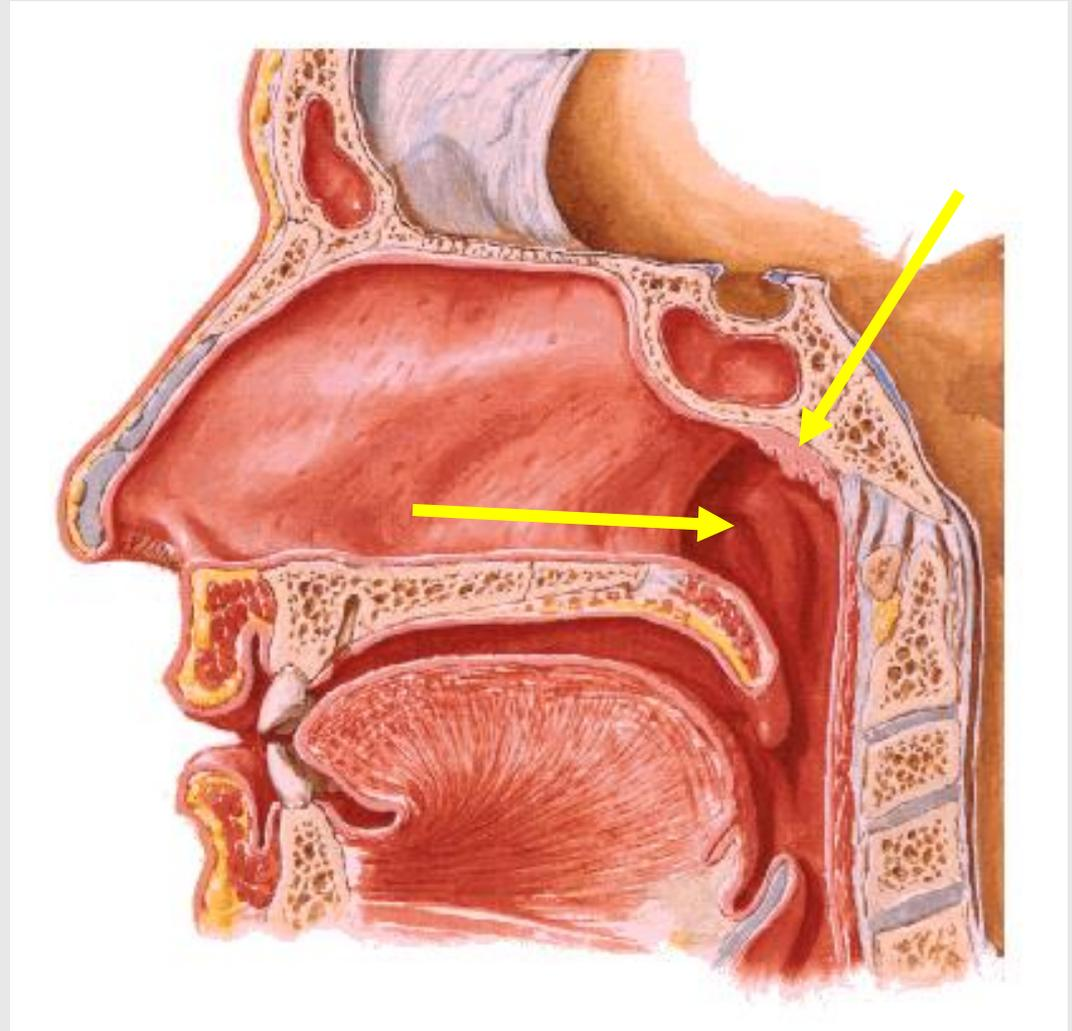

Oro-pharynx

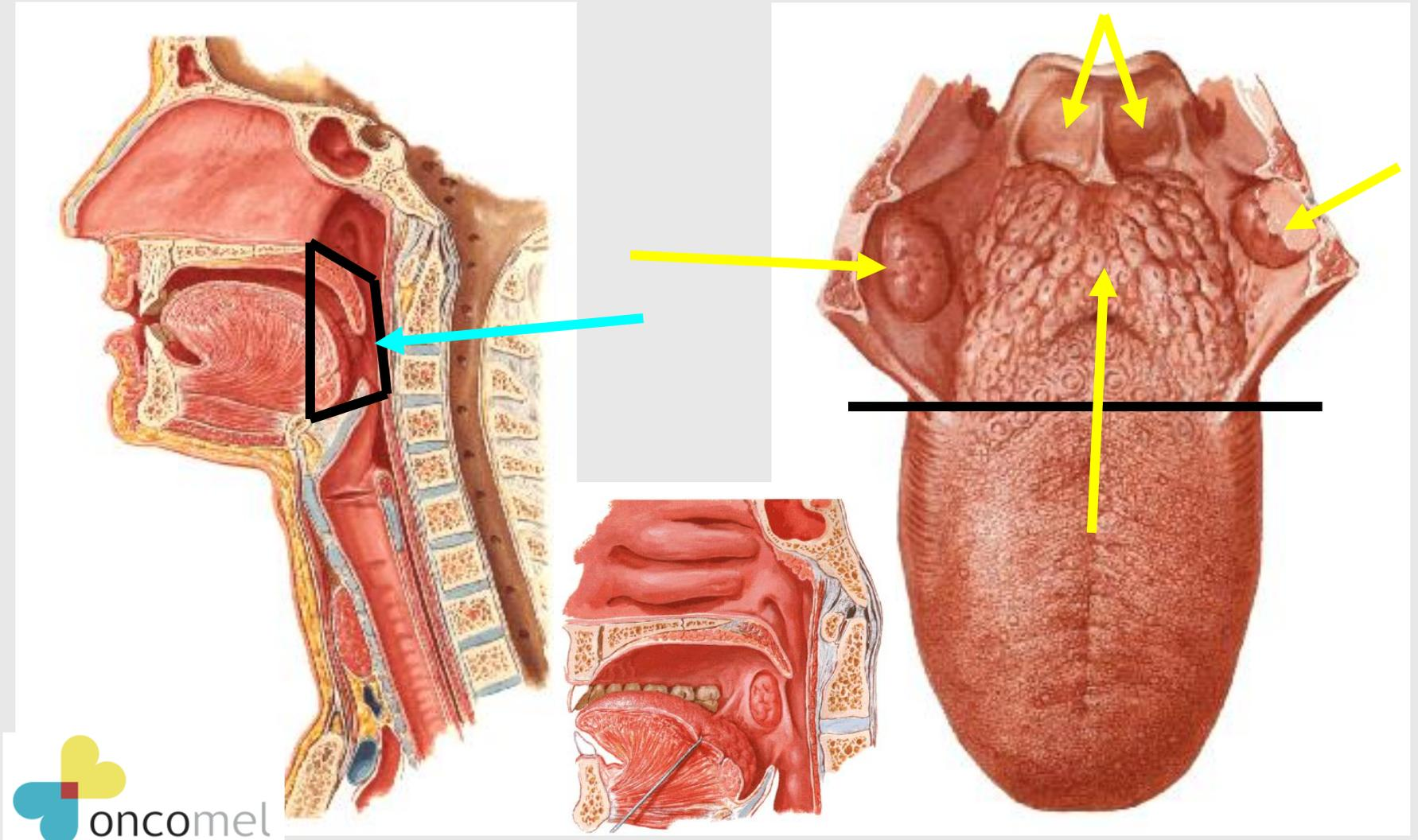

Hypo-pharynx

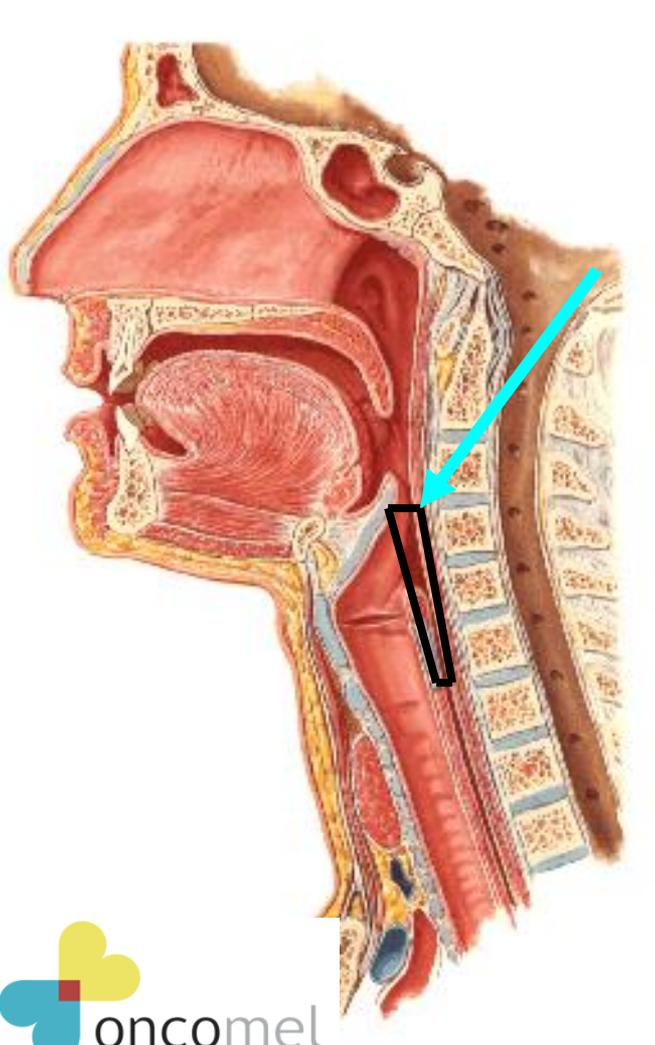

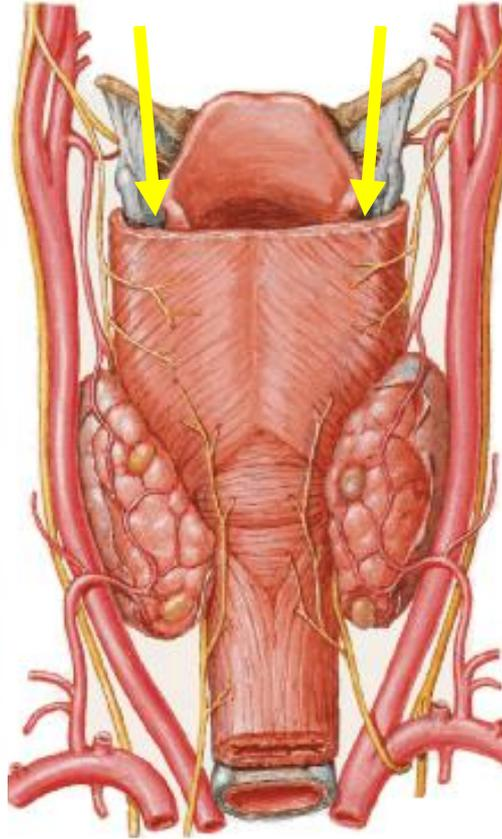

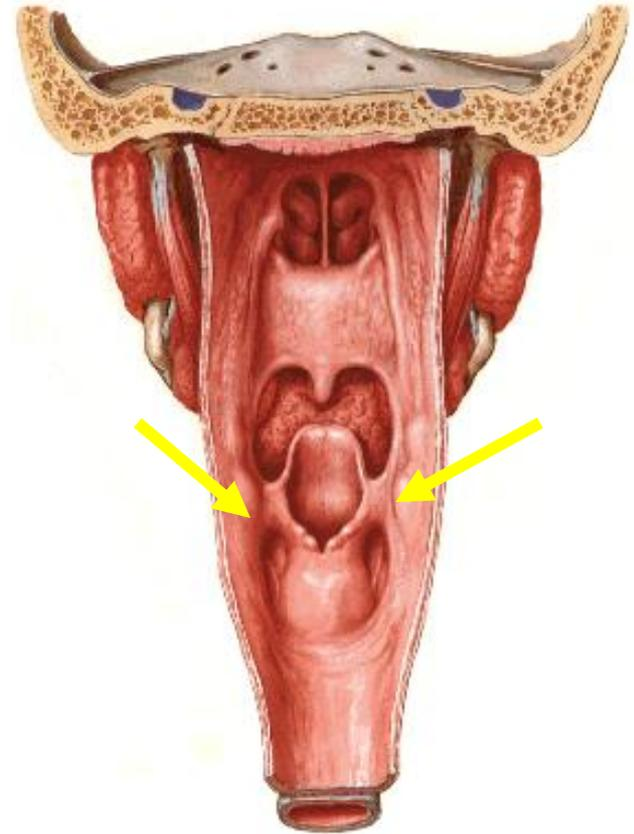

Larynx



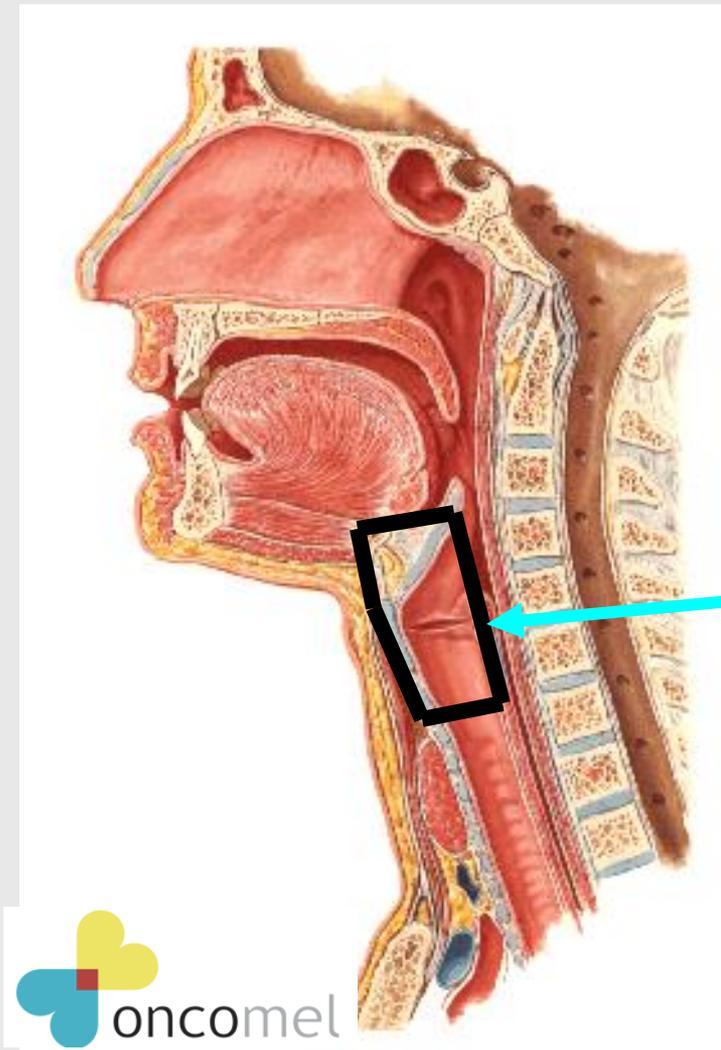

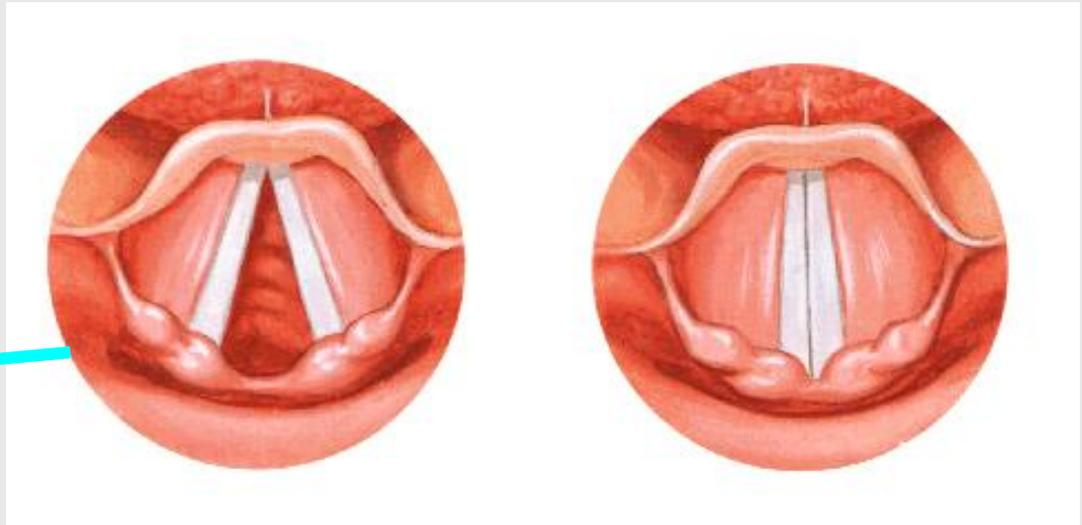

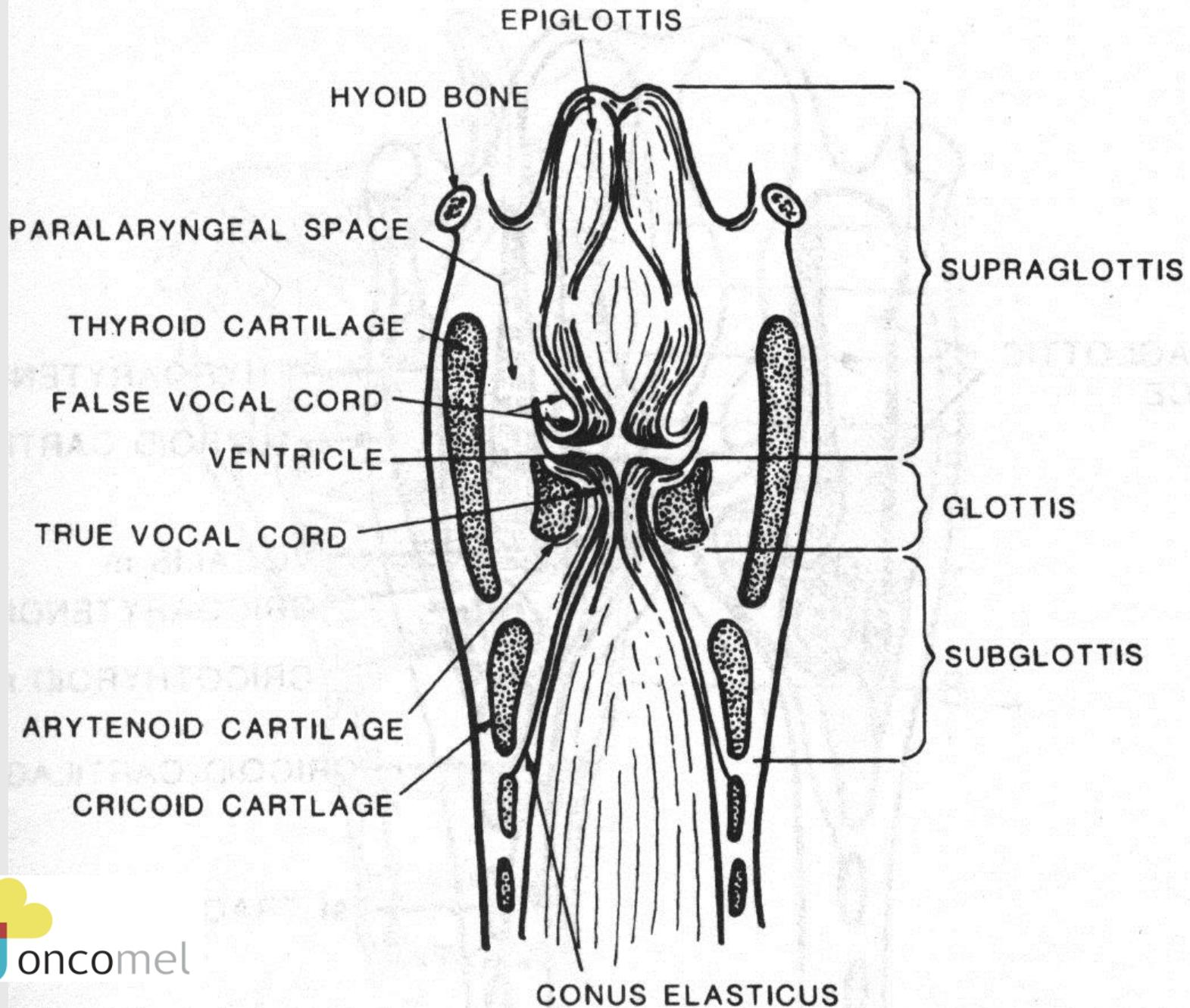

Radiographies standards





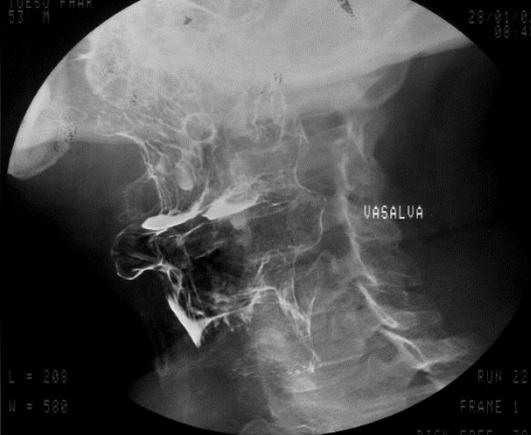

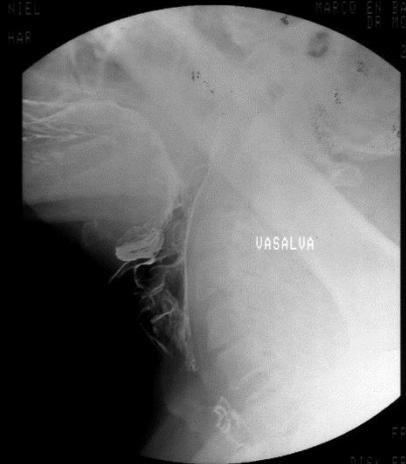

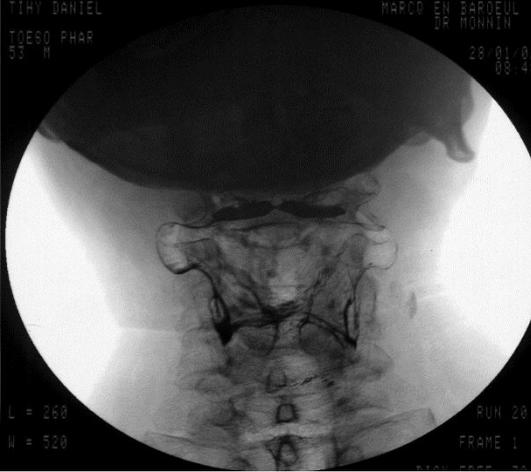

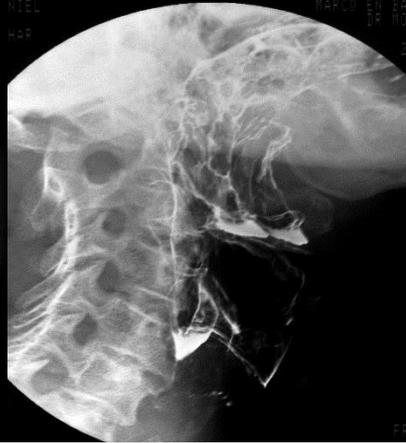

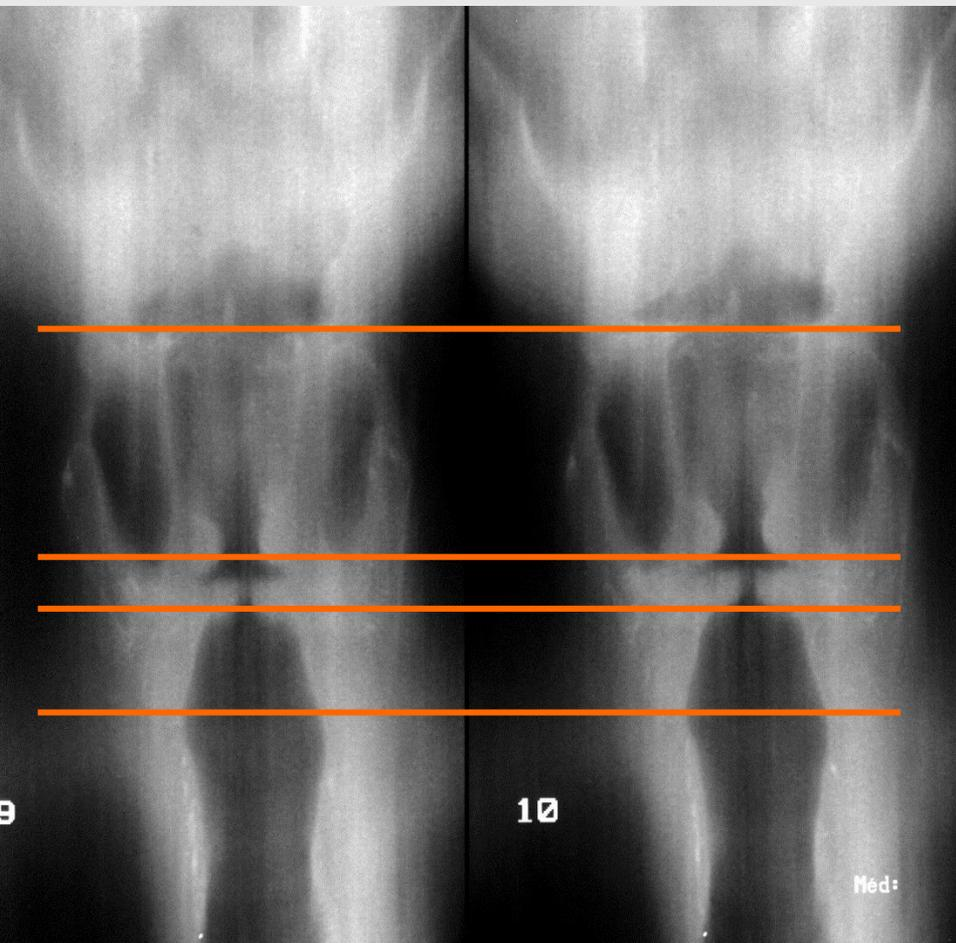

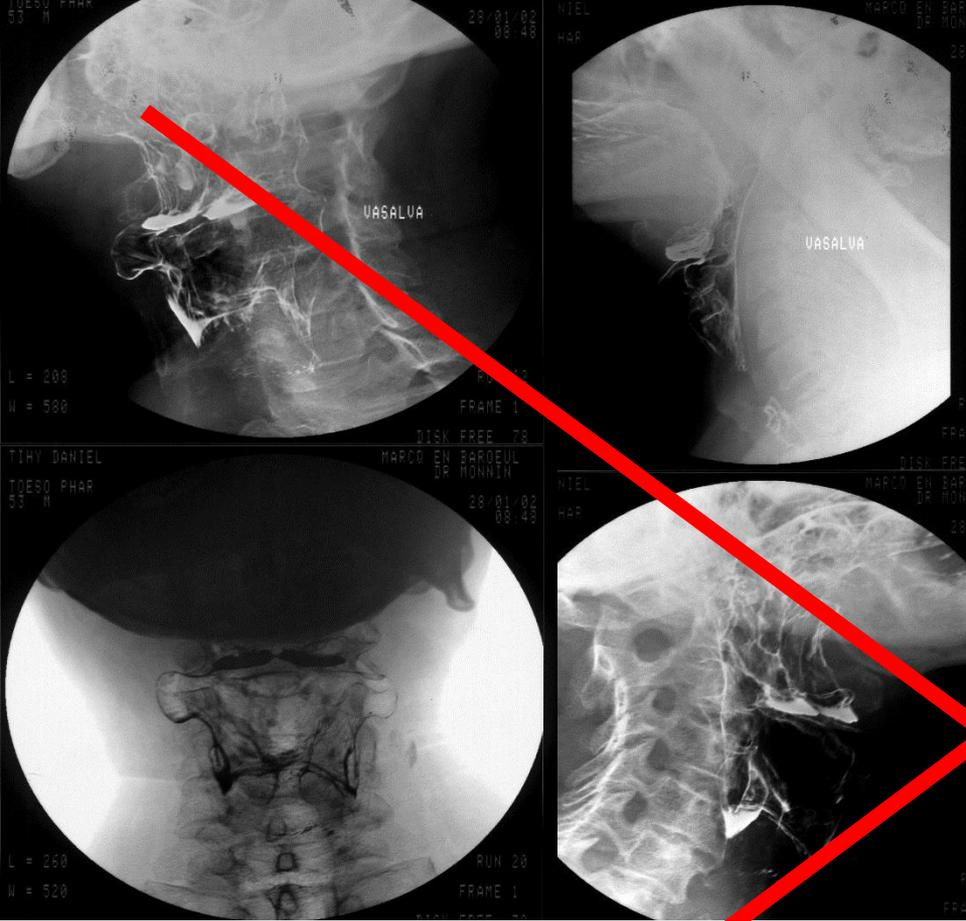

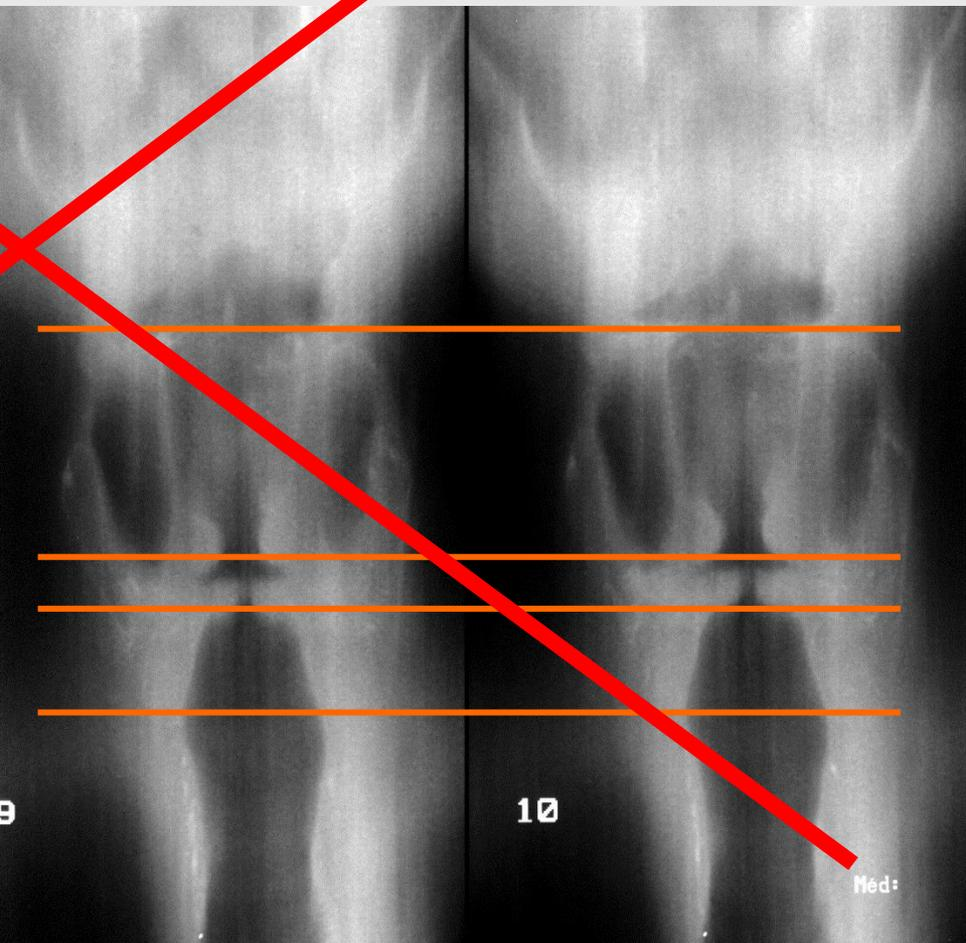

Zenker



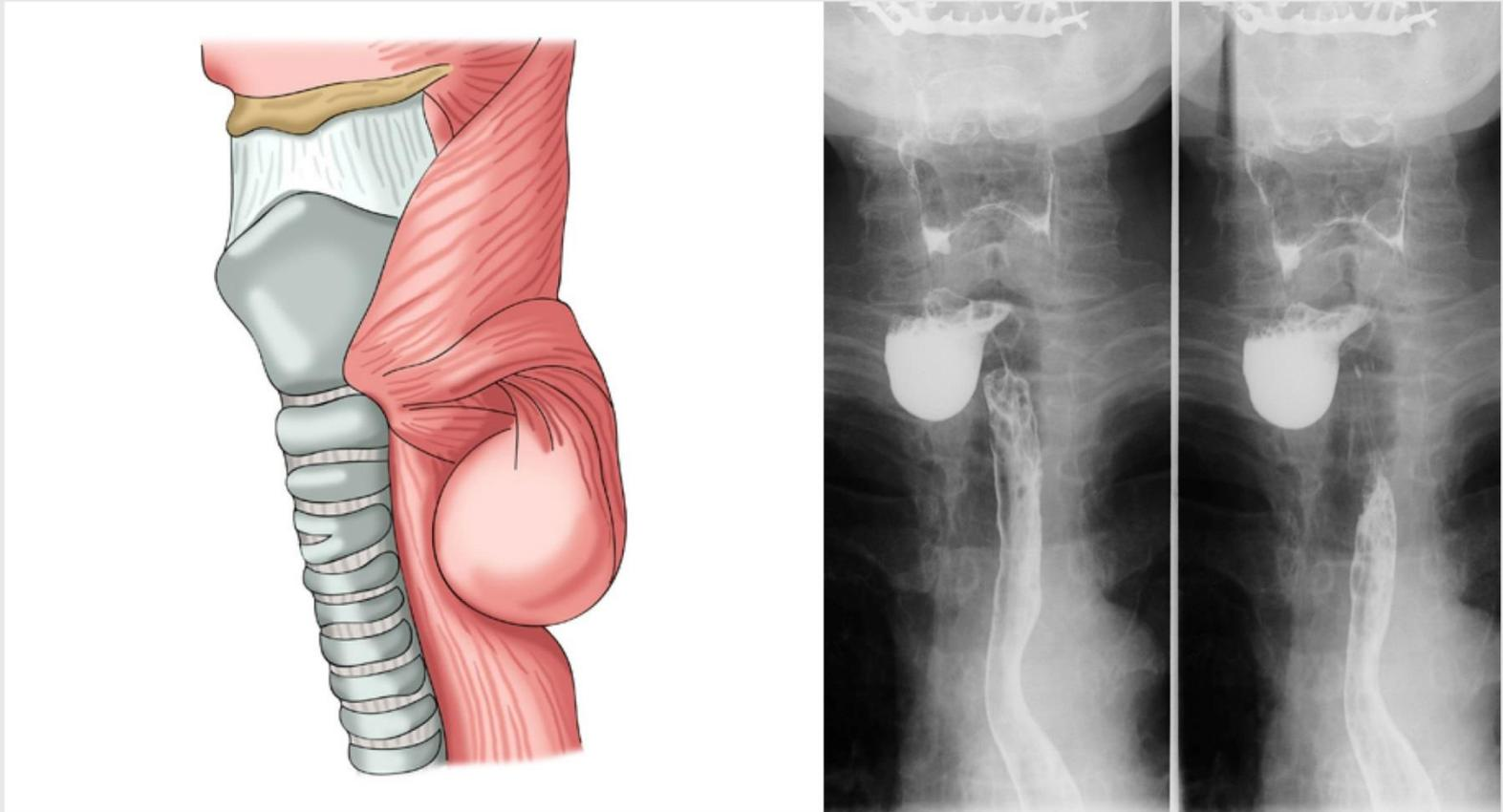

Imagerie en coupes

TDM
ou
IRM
?

Espaces profonds
Naso, Oropharynx
Cavité Buccale
Glandes salivaires

=

IRM

Hypopharynx
Larynx
Masse cervicale
=
TDM

SUS HYOÏDIEN

IRM
+/-TDM

TDM

SOUS HYOÏDIEN



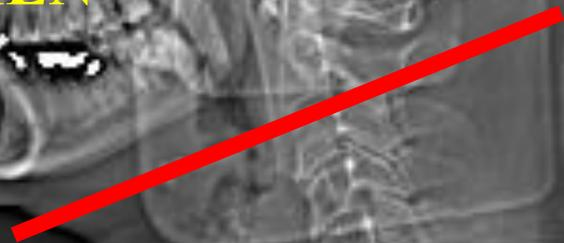

**IRM > TDM : étude anatomique de la tête,
meilleure « caractérisation tissulaire »**

MAIS

TDM > IRM sur le cou : artéfact de déglutition, de respiration, de susceptibilité sur les séquences courtes en écho de gradient, l'IRM n'intervient que rarement (en deuxième intention)



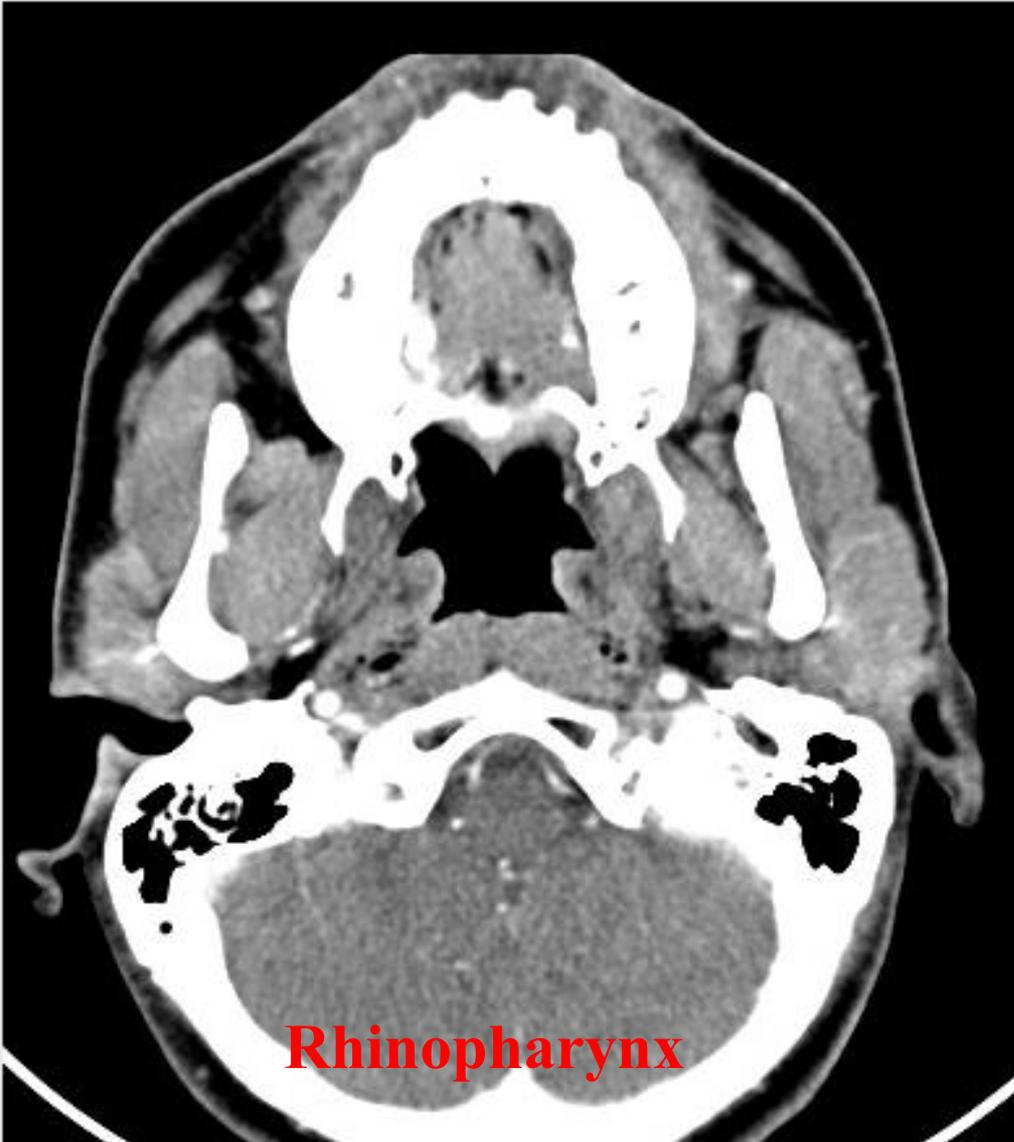

Rhinopharynx

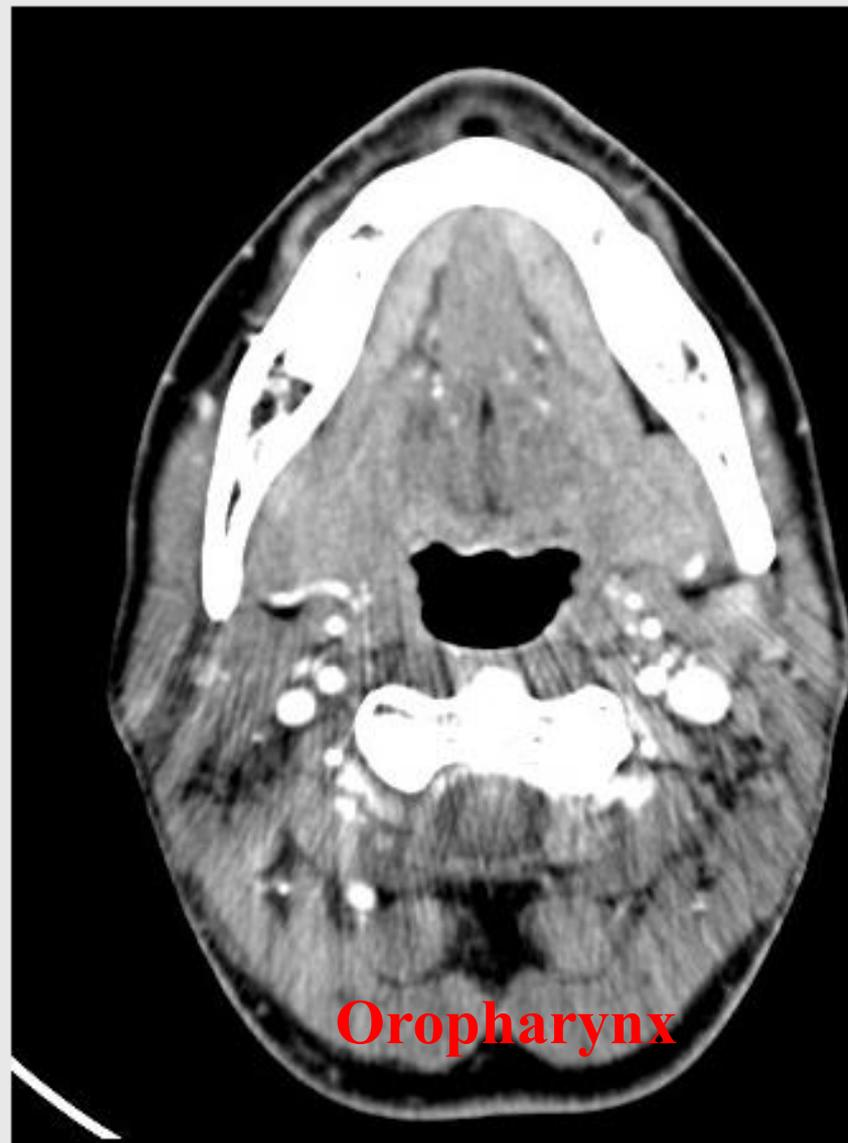

Oropharynx

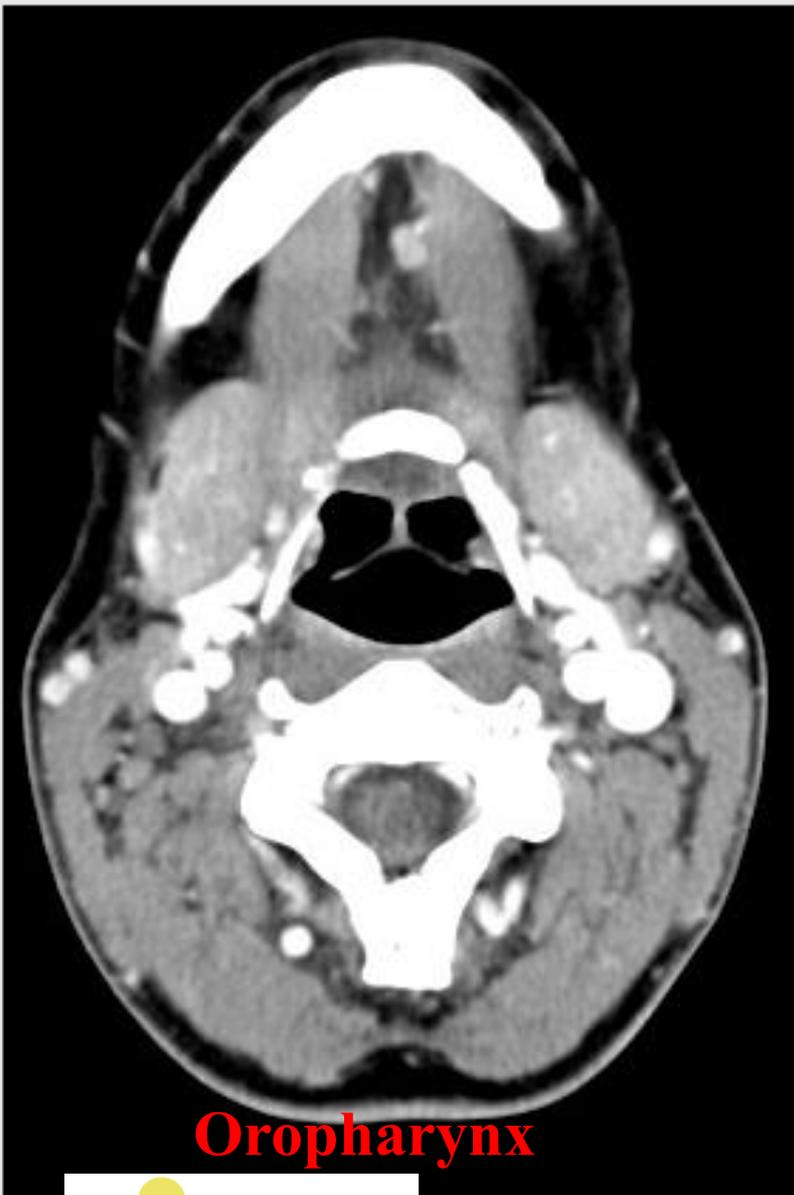

Oropharynx

**Larynx
(sus glotte)**

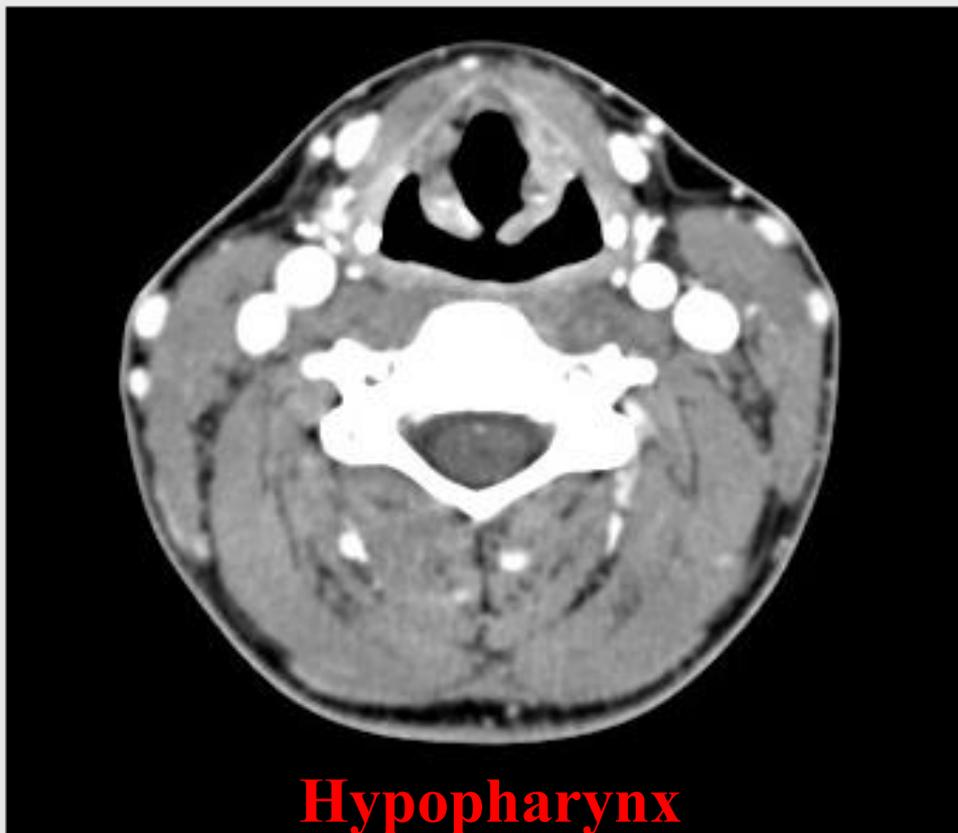

Hypopharynx



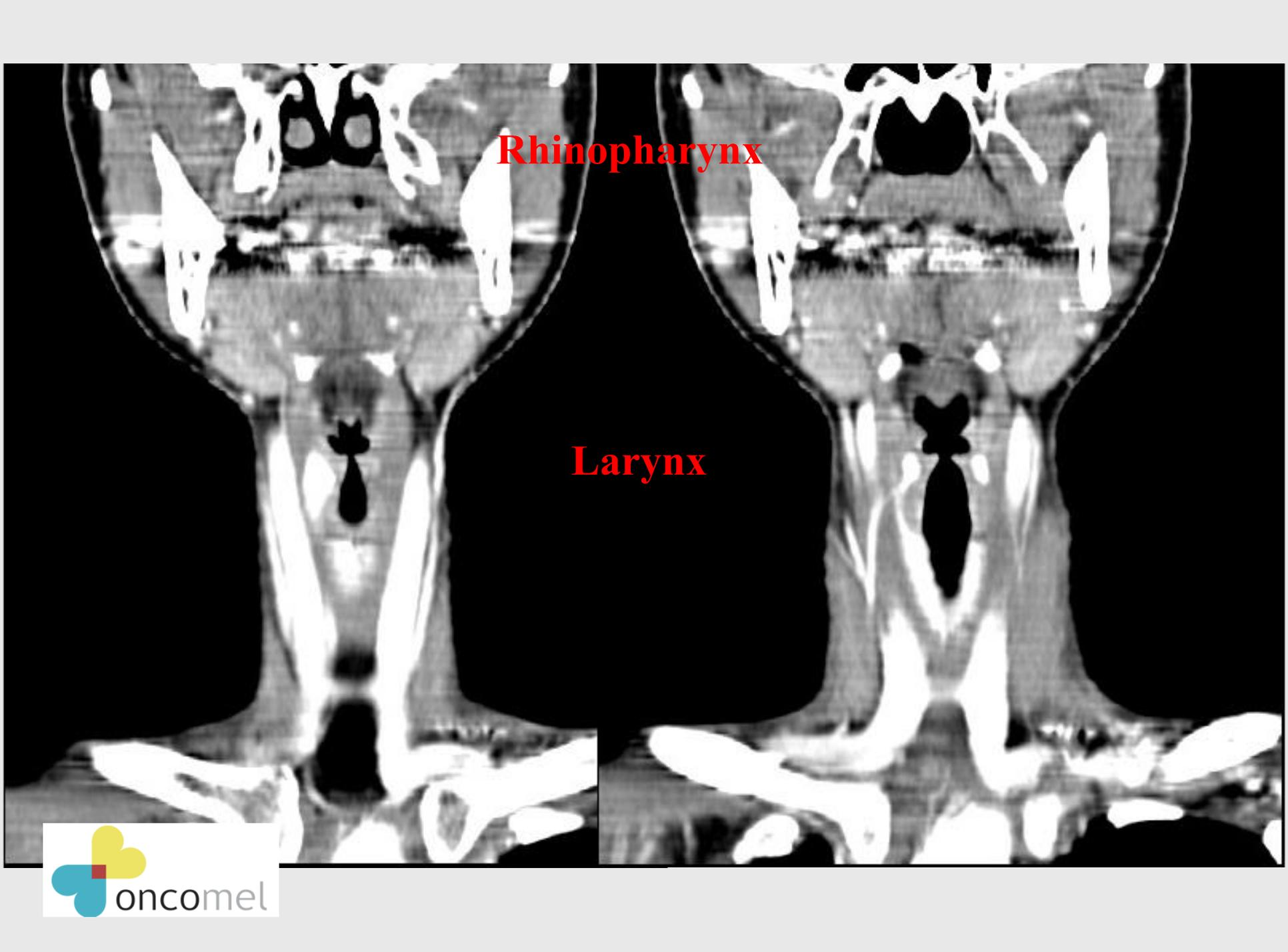

Rhinopharynx

Larynx

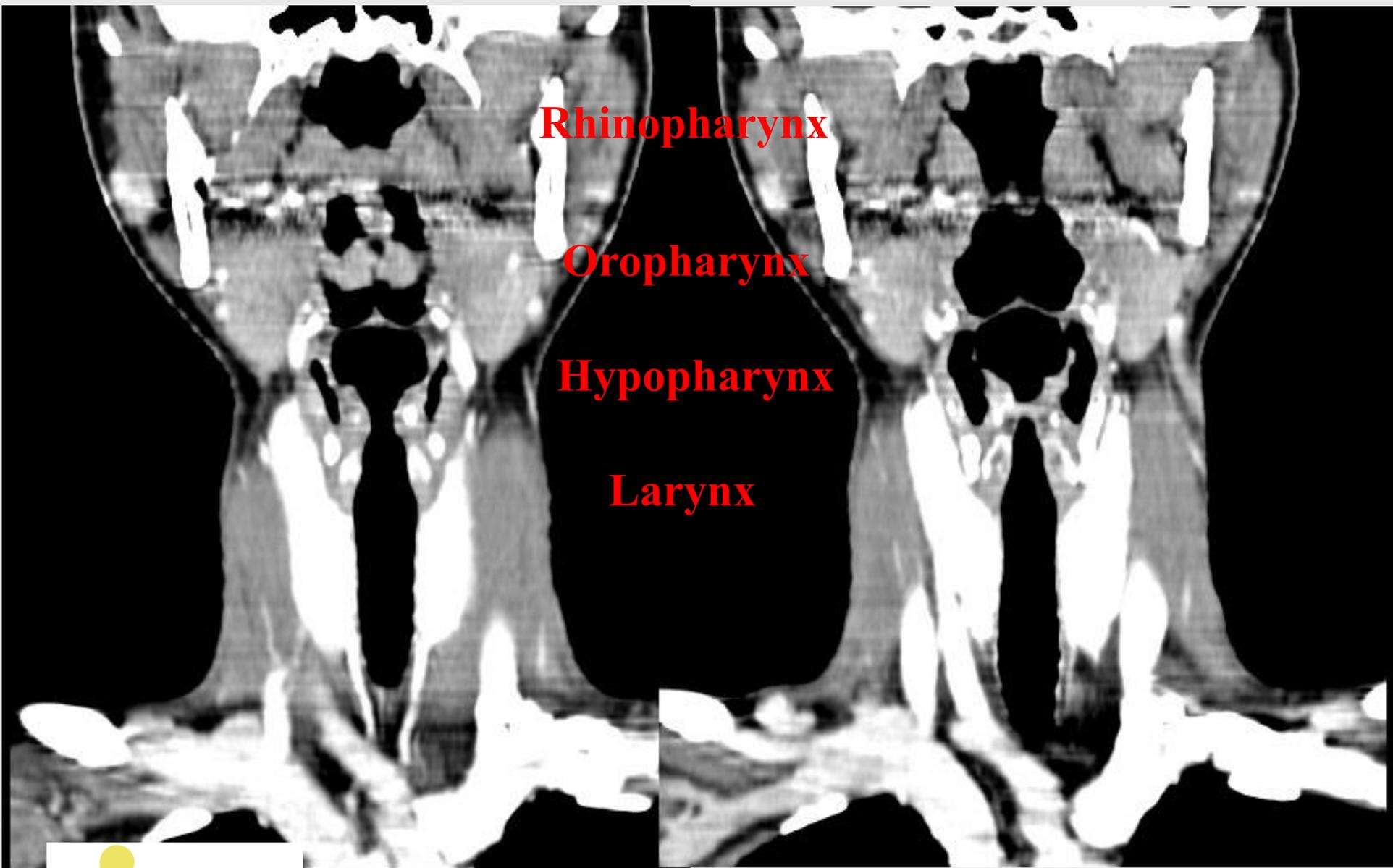

Rhinopharynx

Oropharynx

Hypopharynx

Larynx

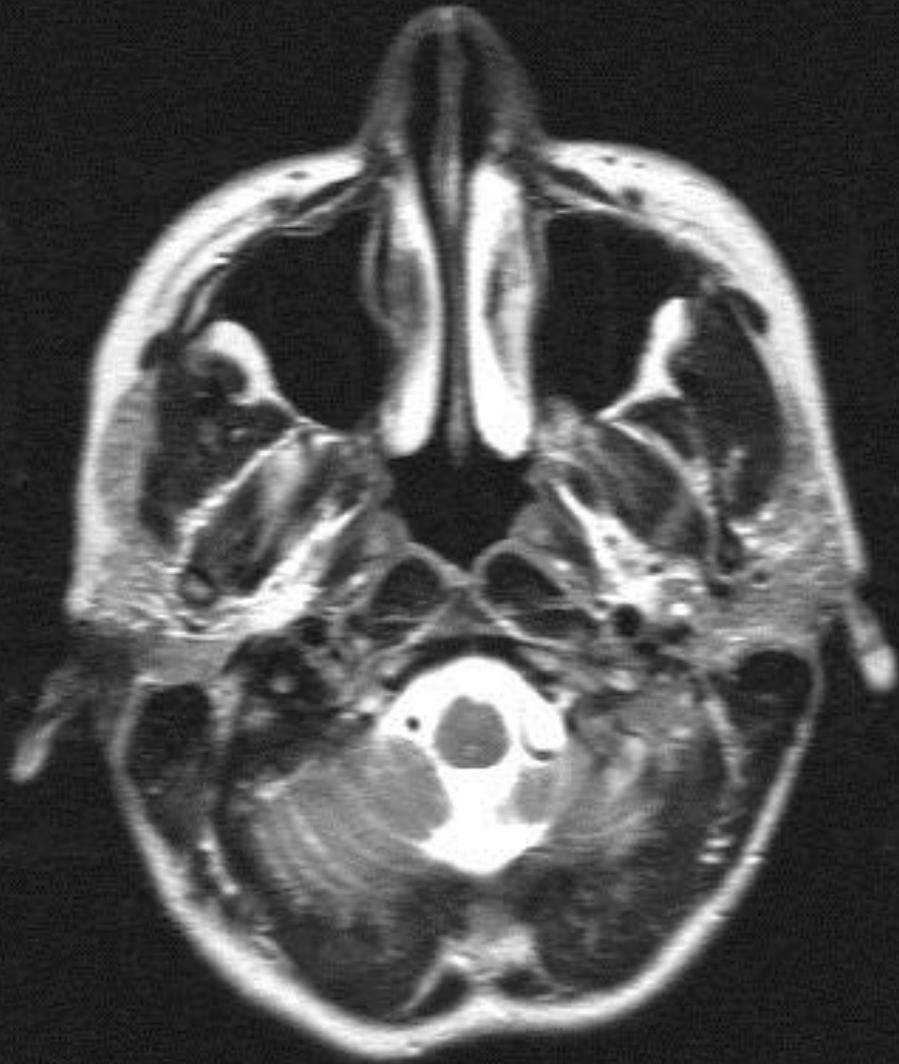

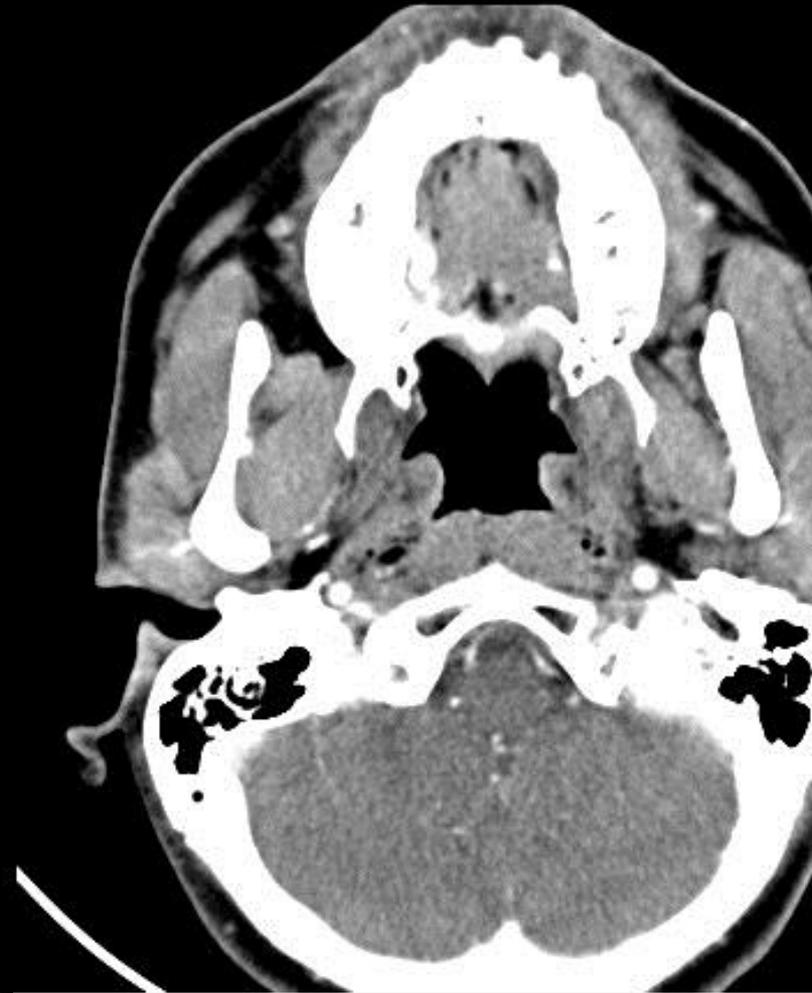

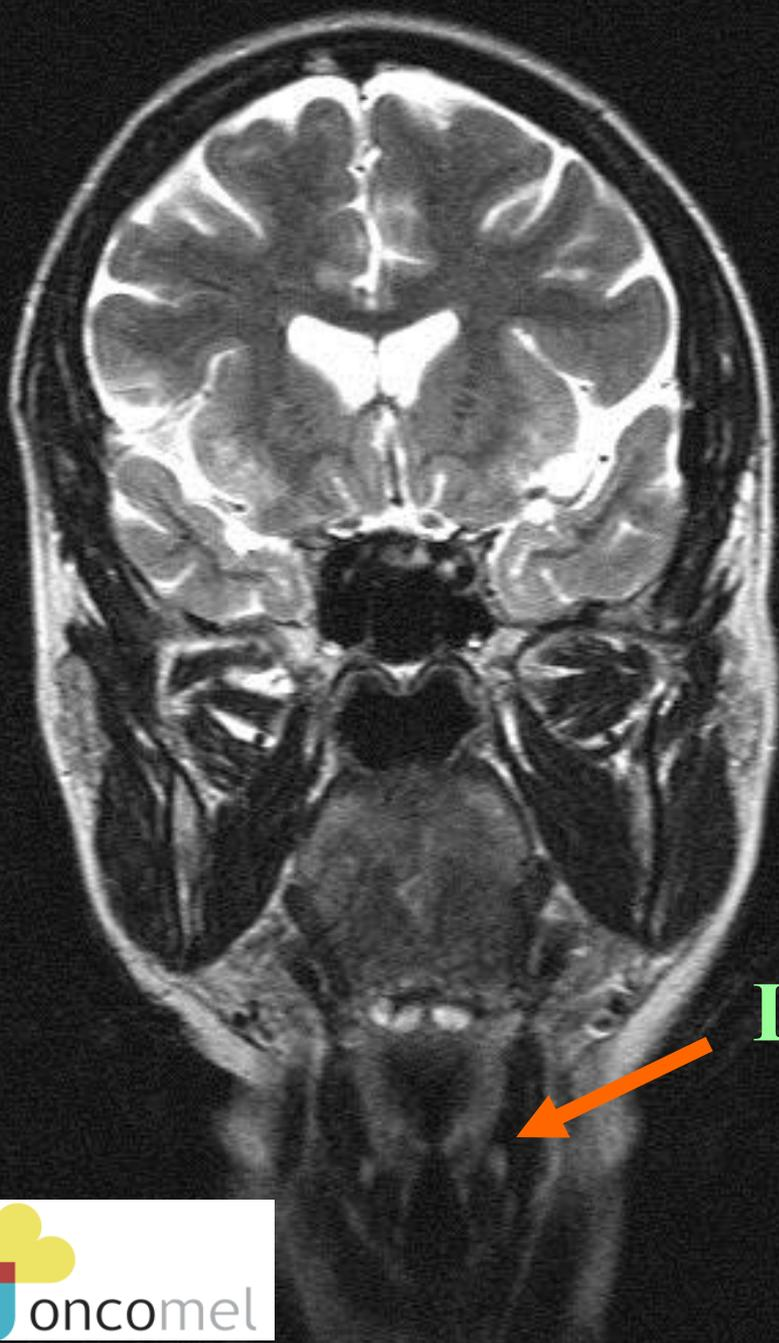

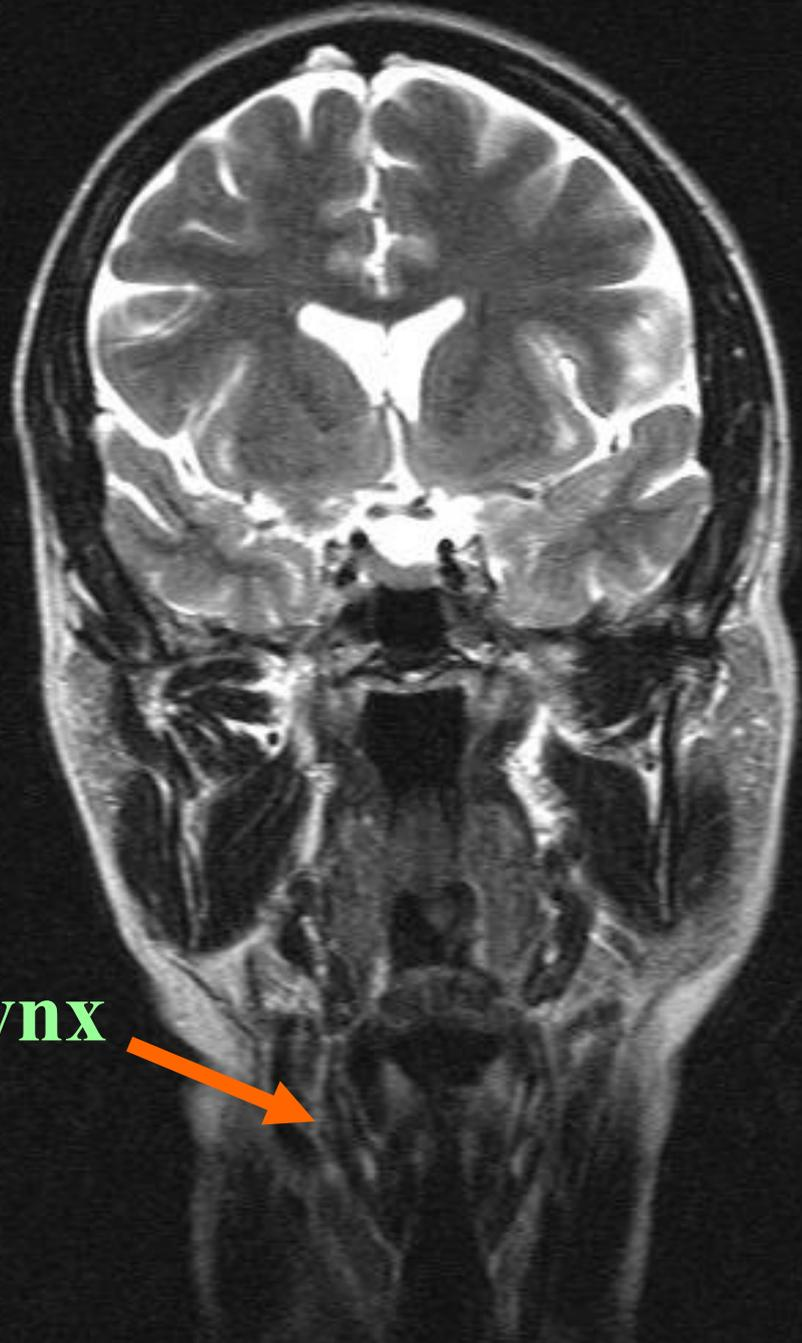

Larynx



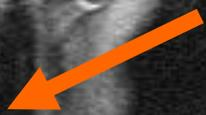

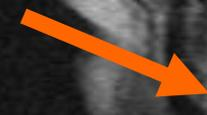

Imagerie = Bilan d'extension





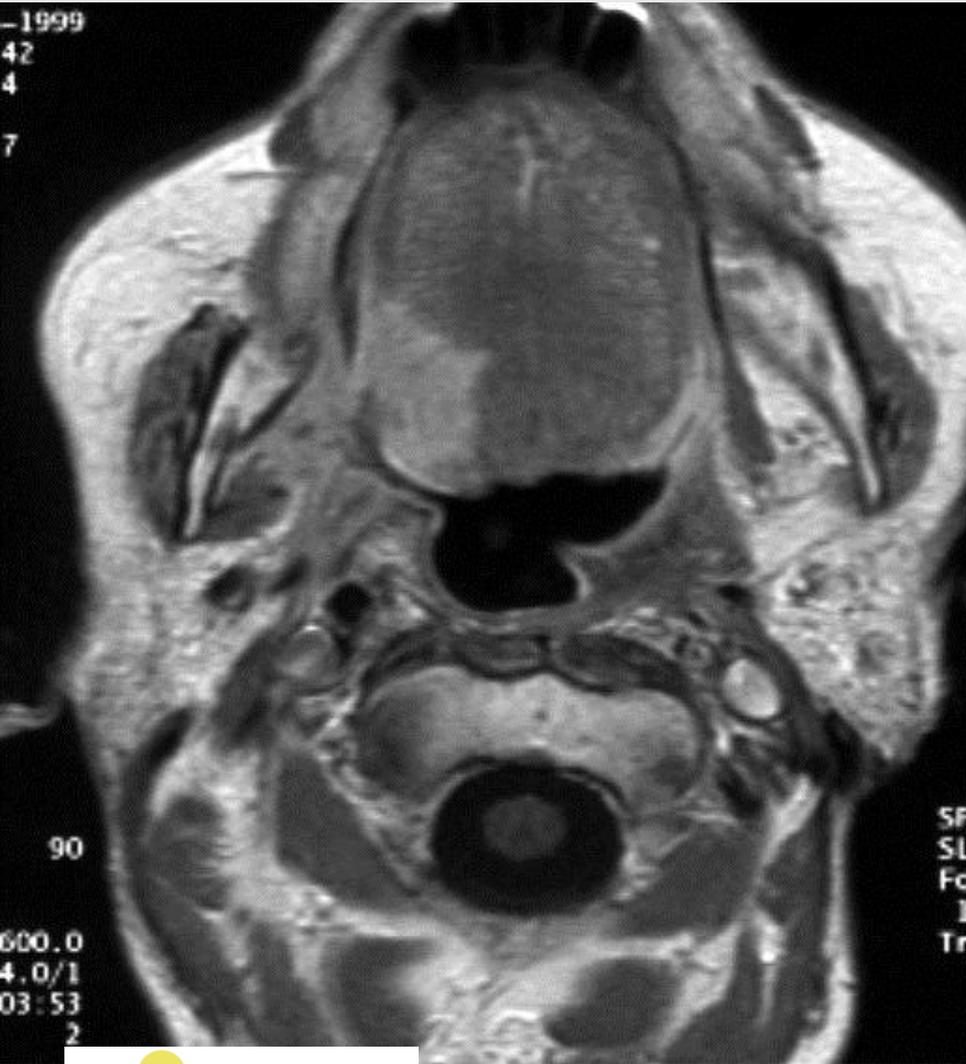

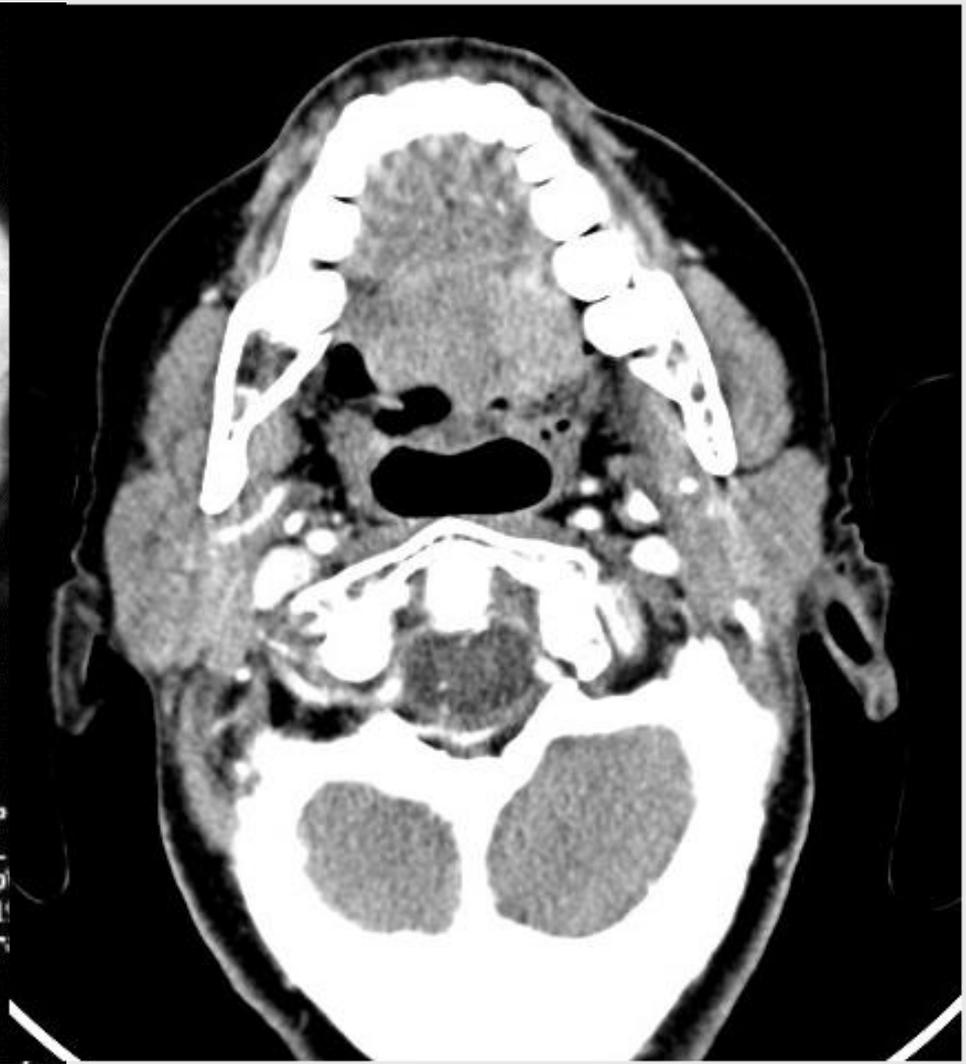

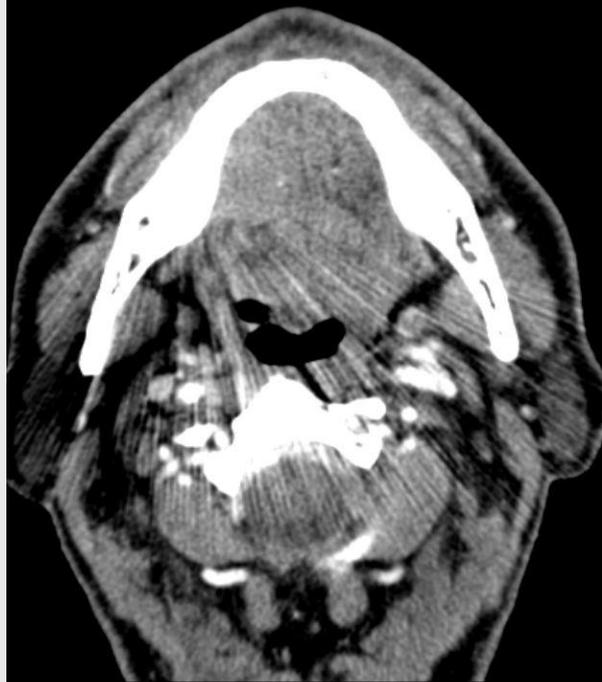

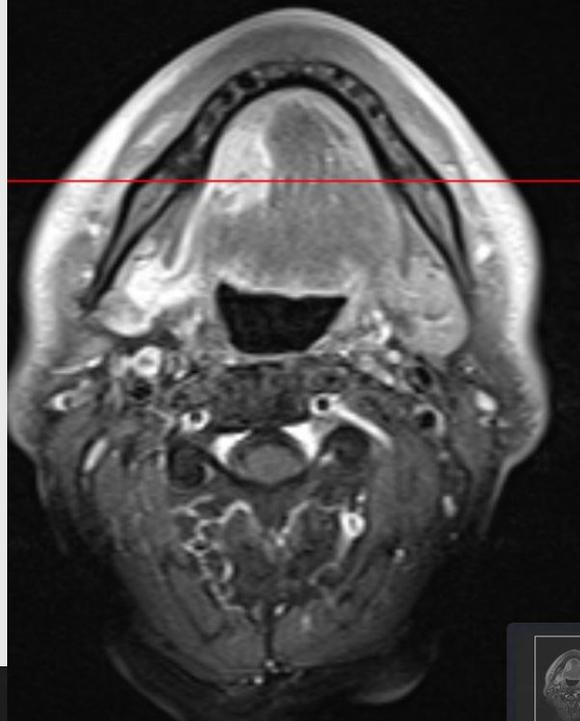

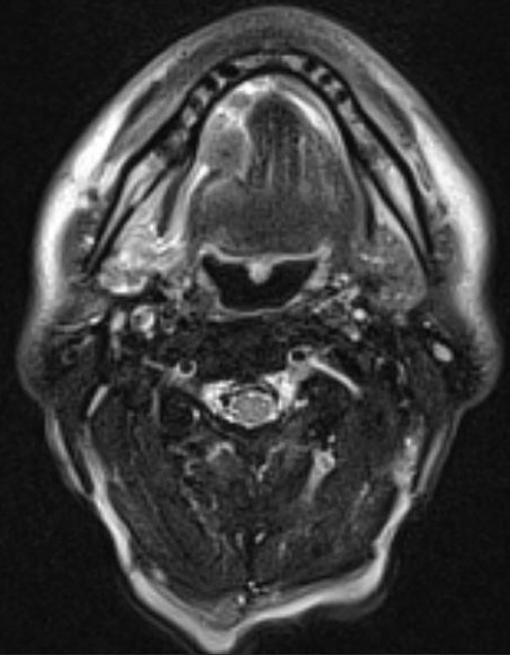

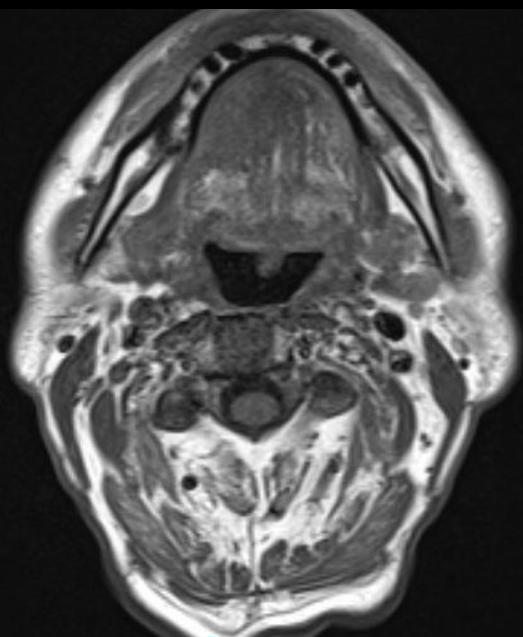

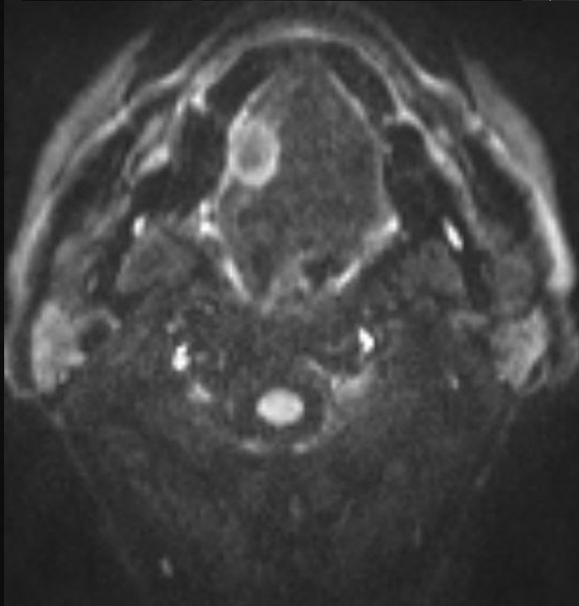

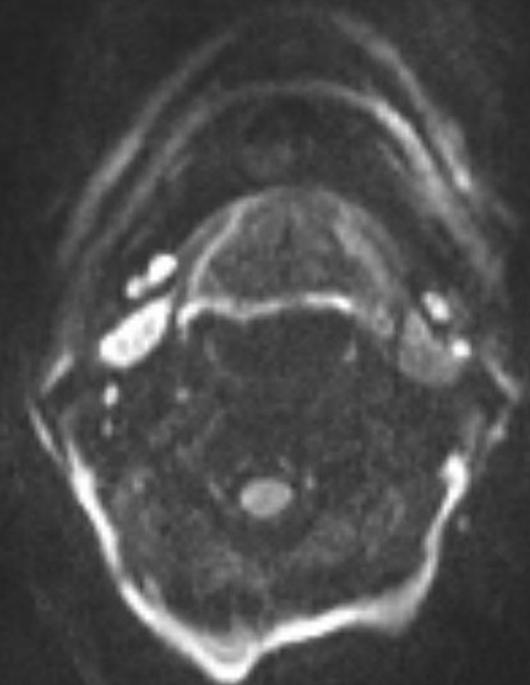

04/11

2011-0
AVE



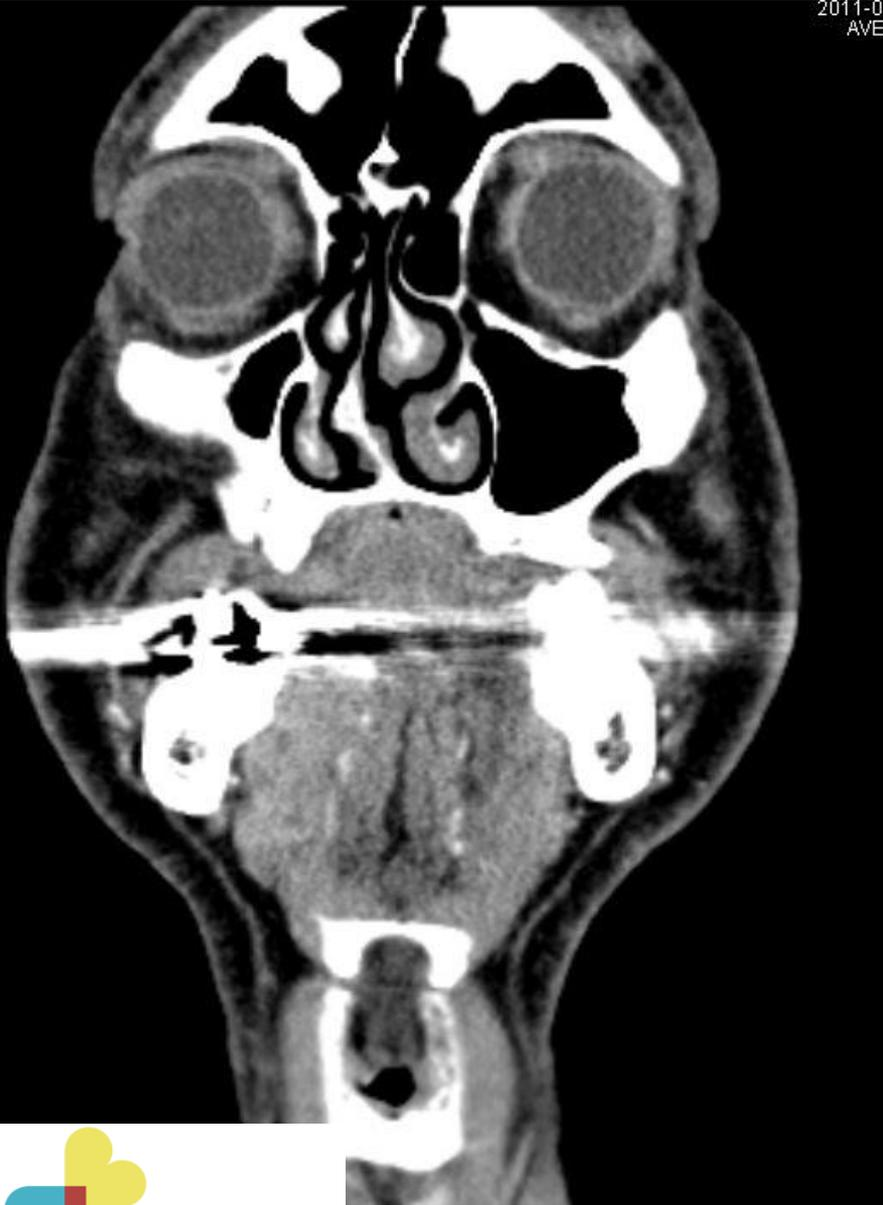

GOU
2011

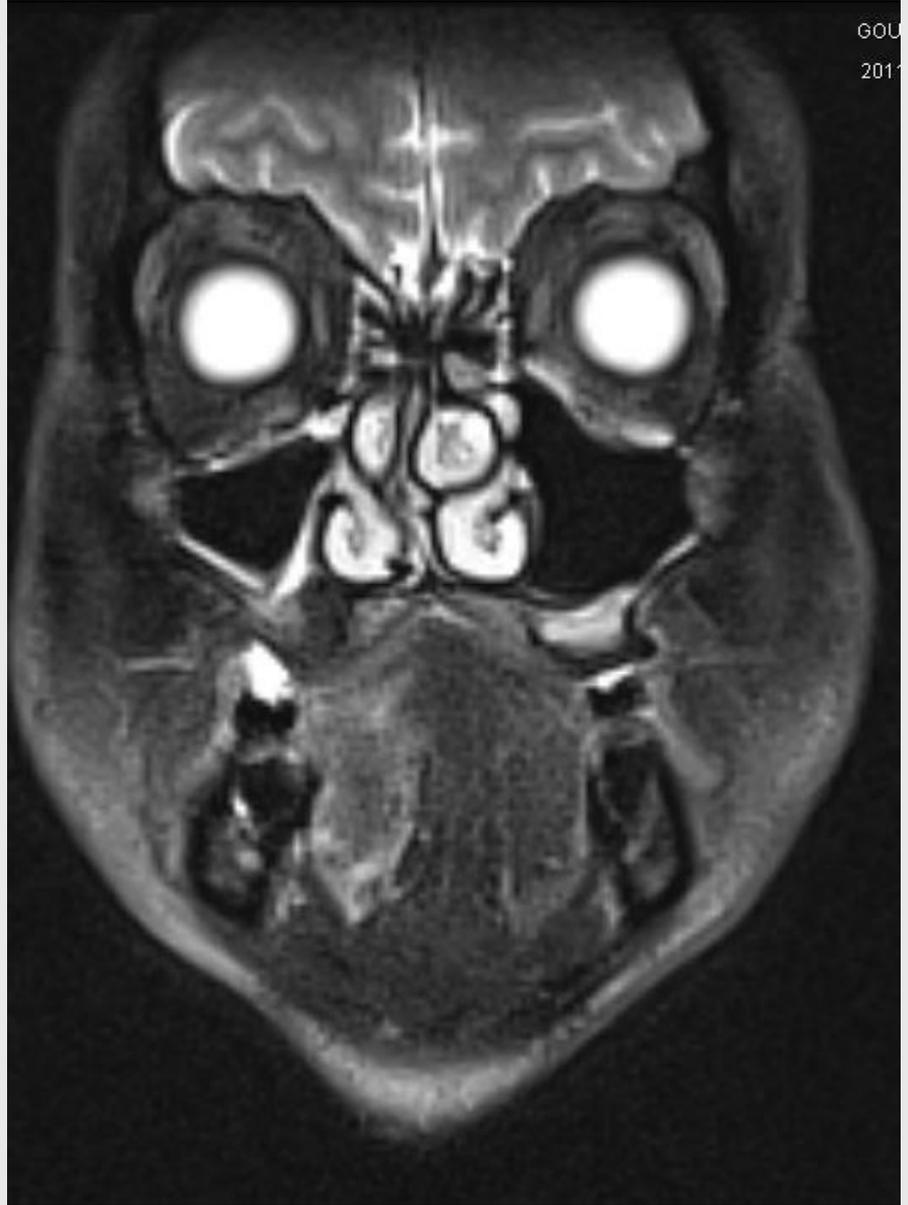

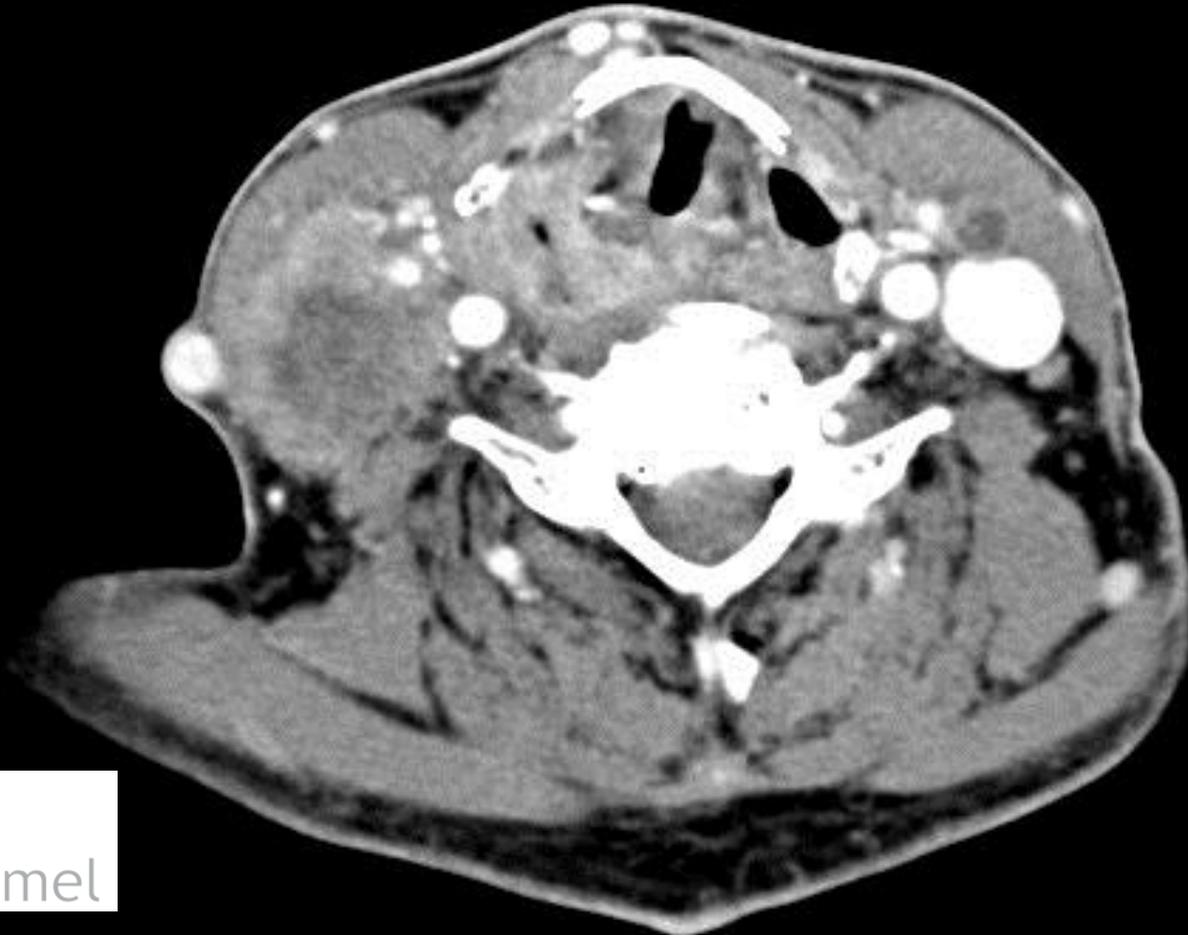

V
A
F
S
A
F
V
A



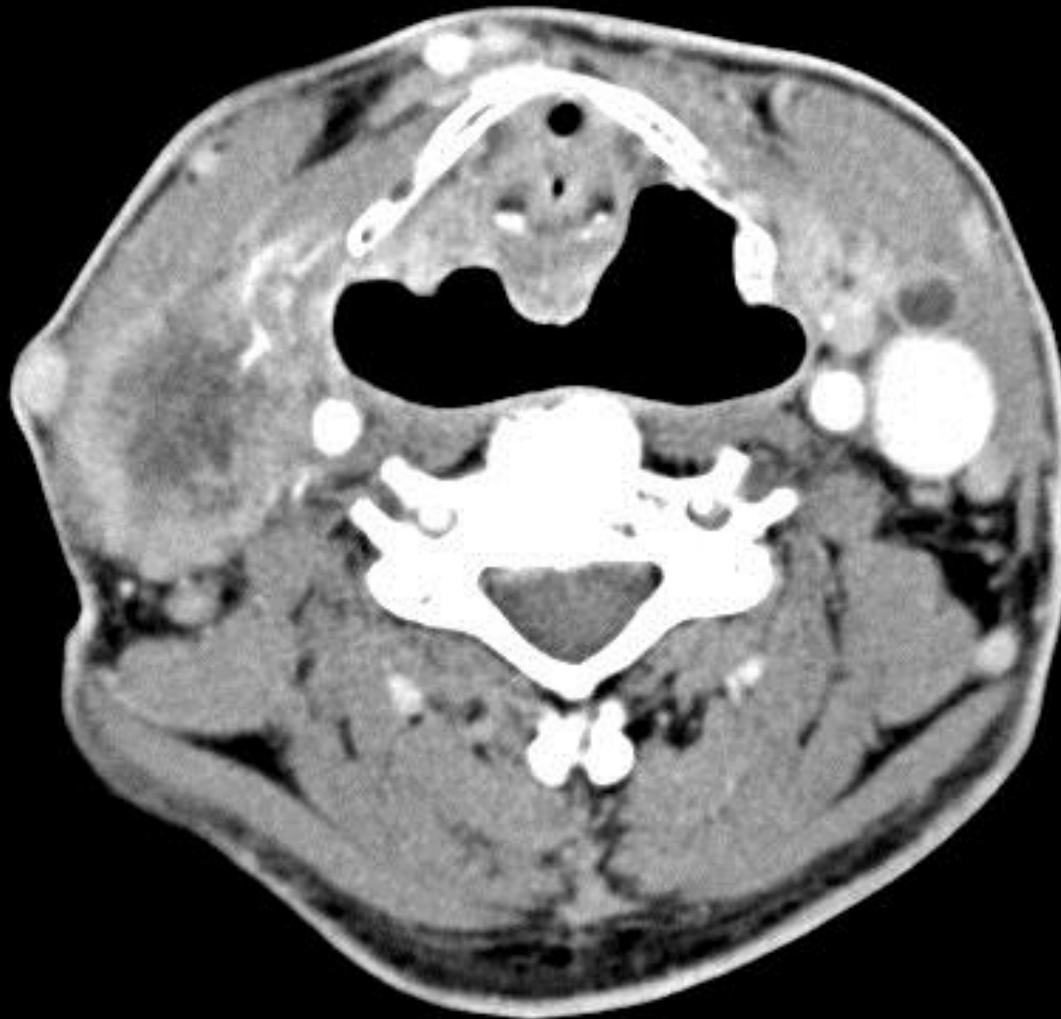

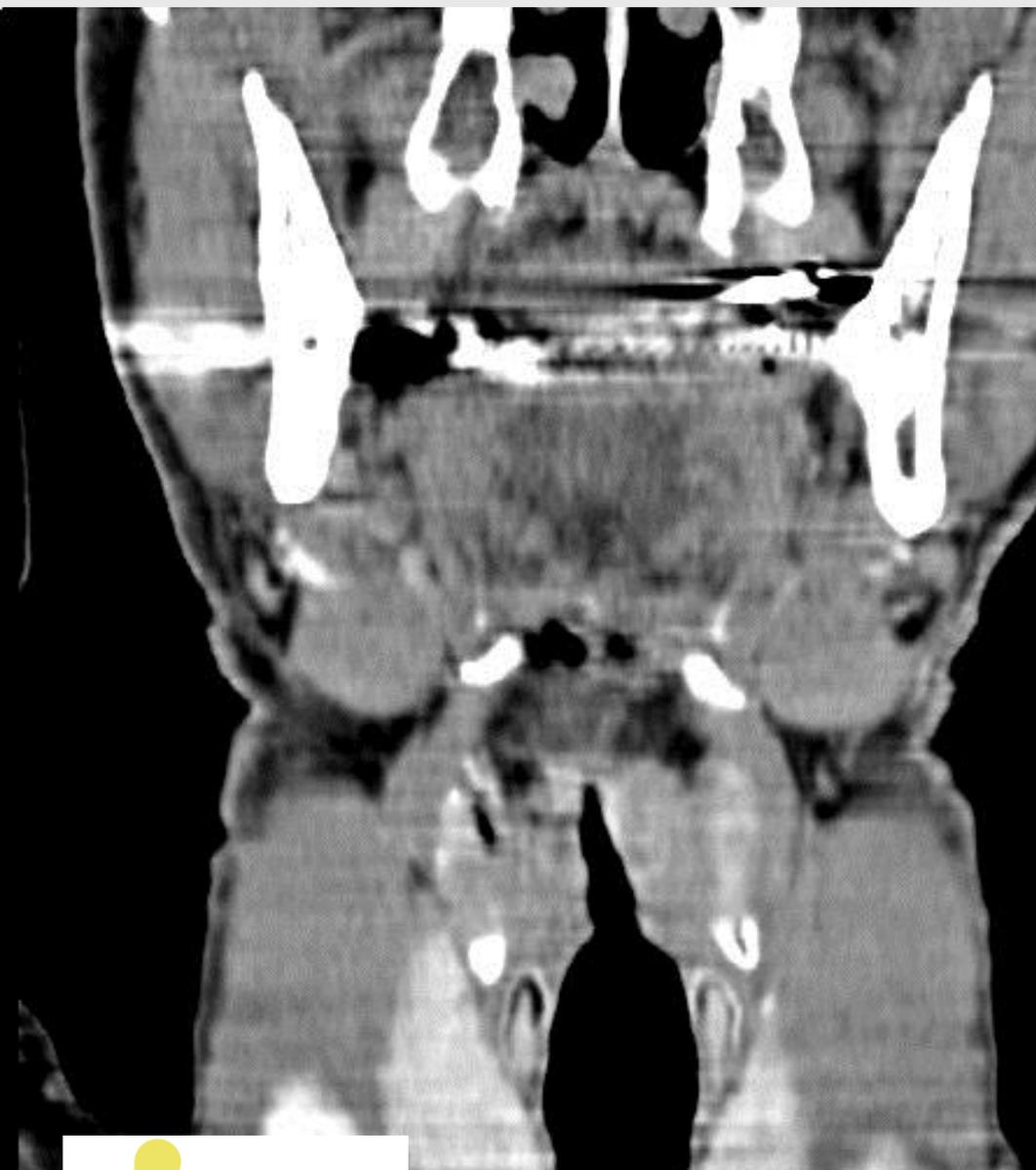

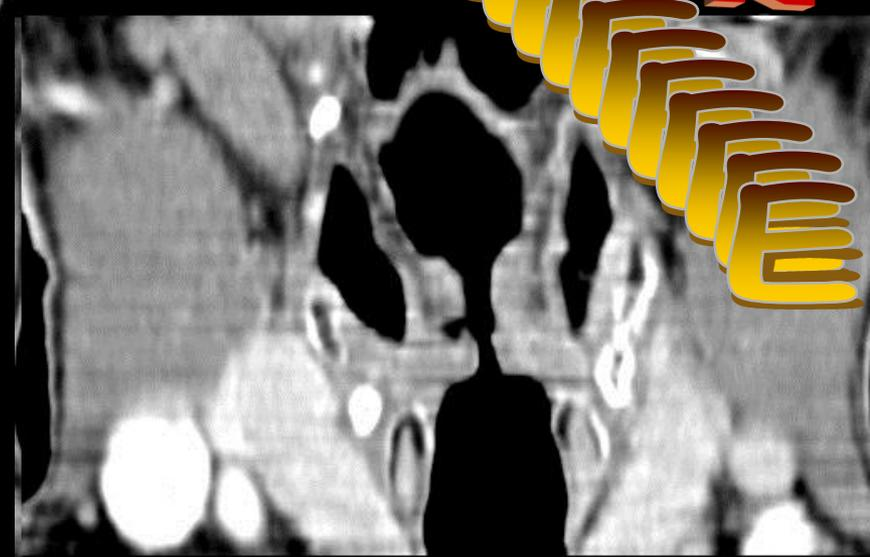

PHOENIX-2

Imagerie = Bilan diagnostique



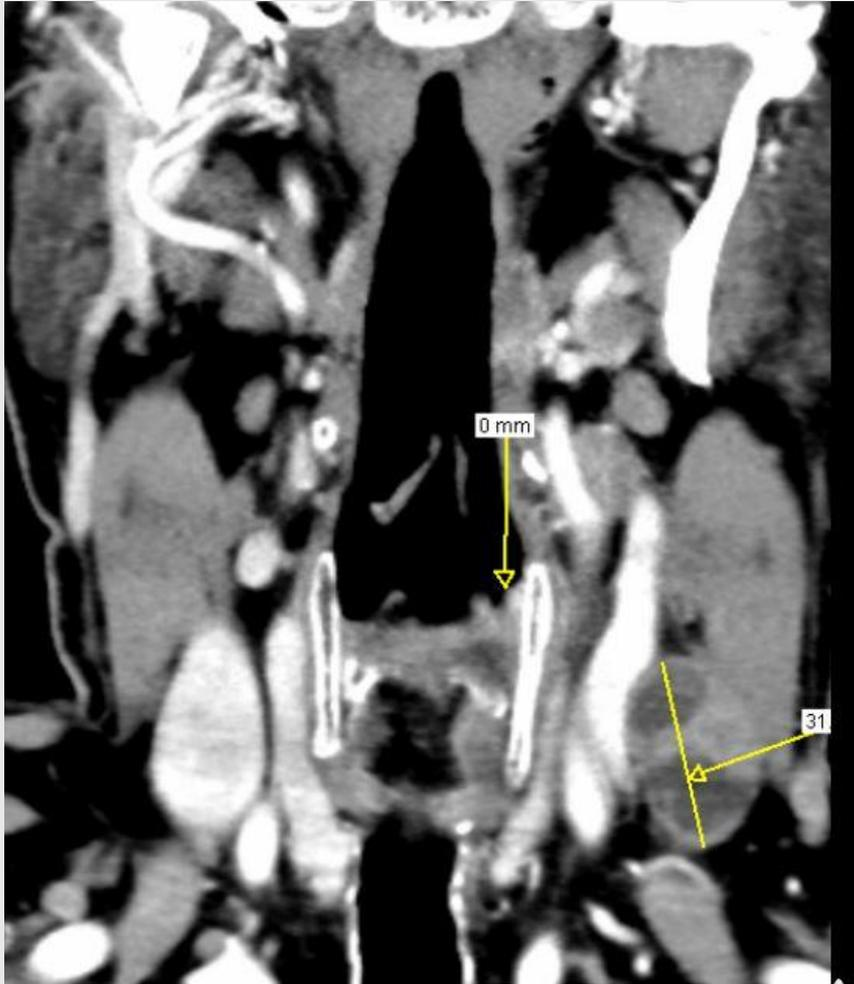

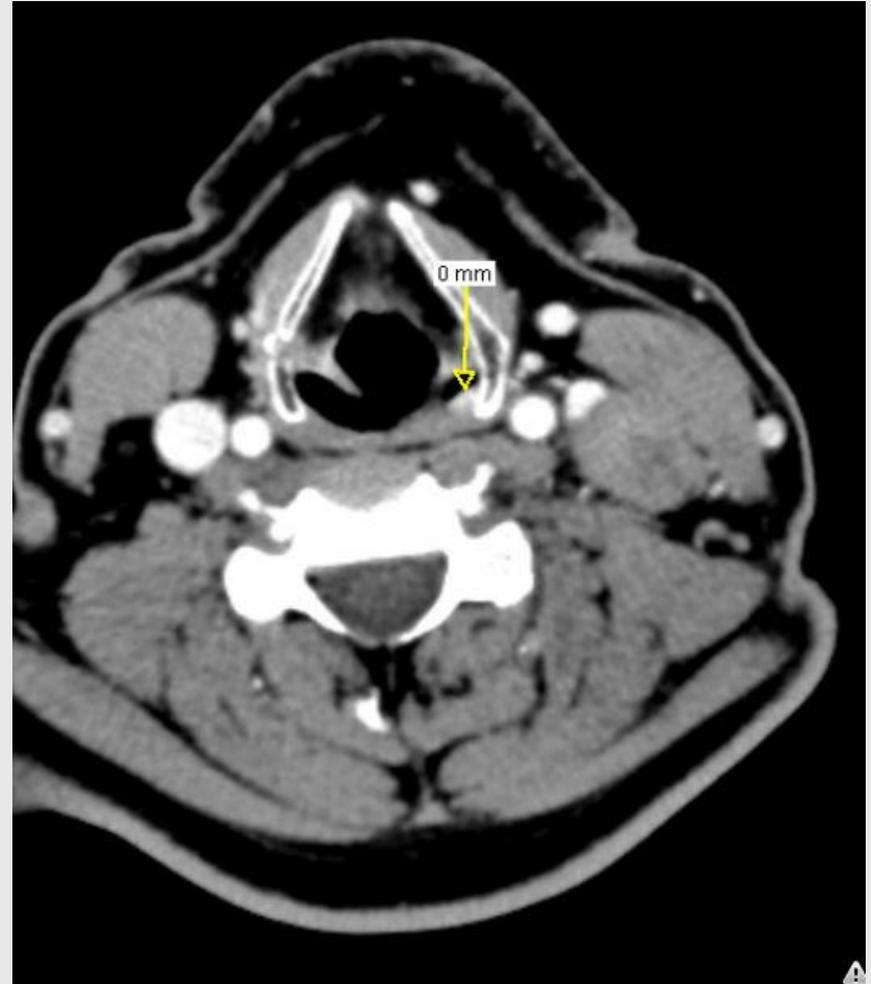

Imagerie = Bilan d'extension



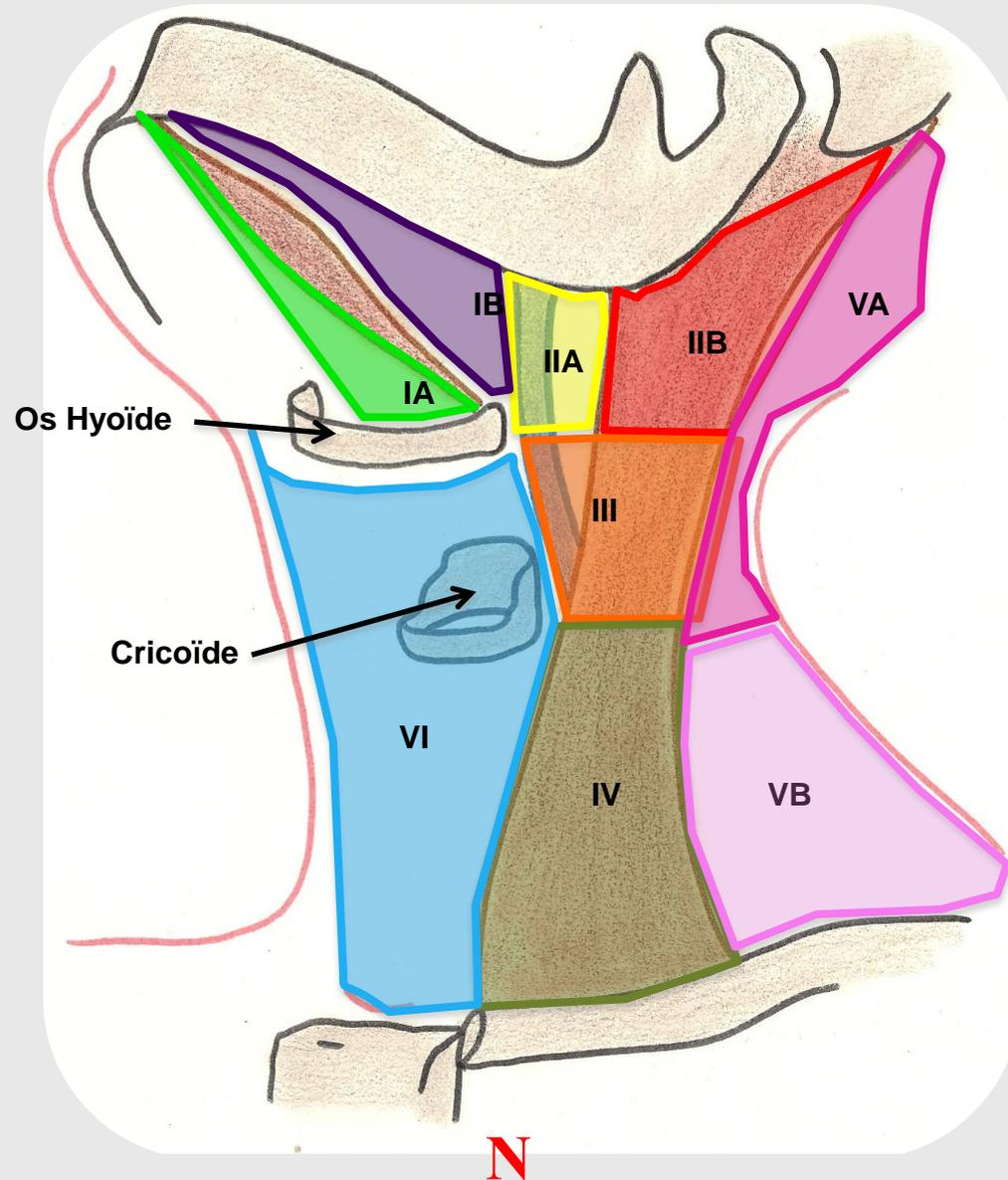

Imagerie = Bilan d'extension



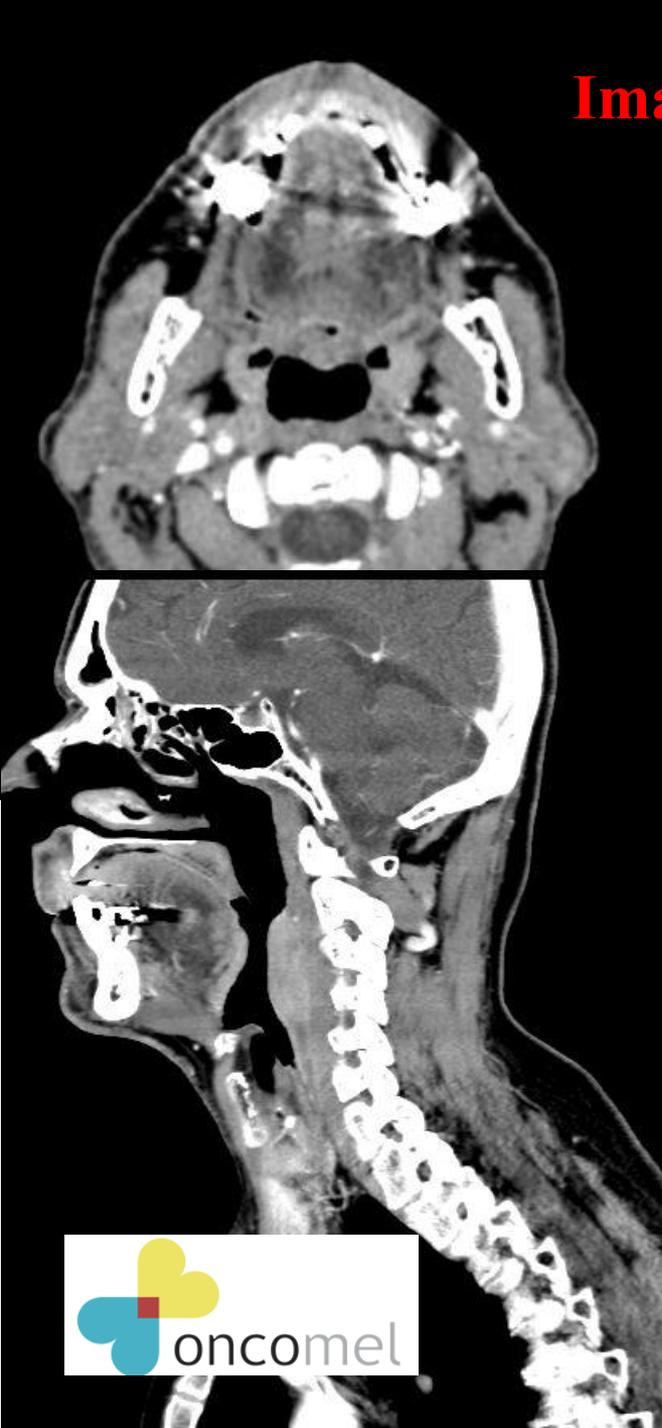

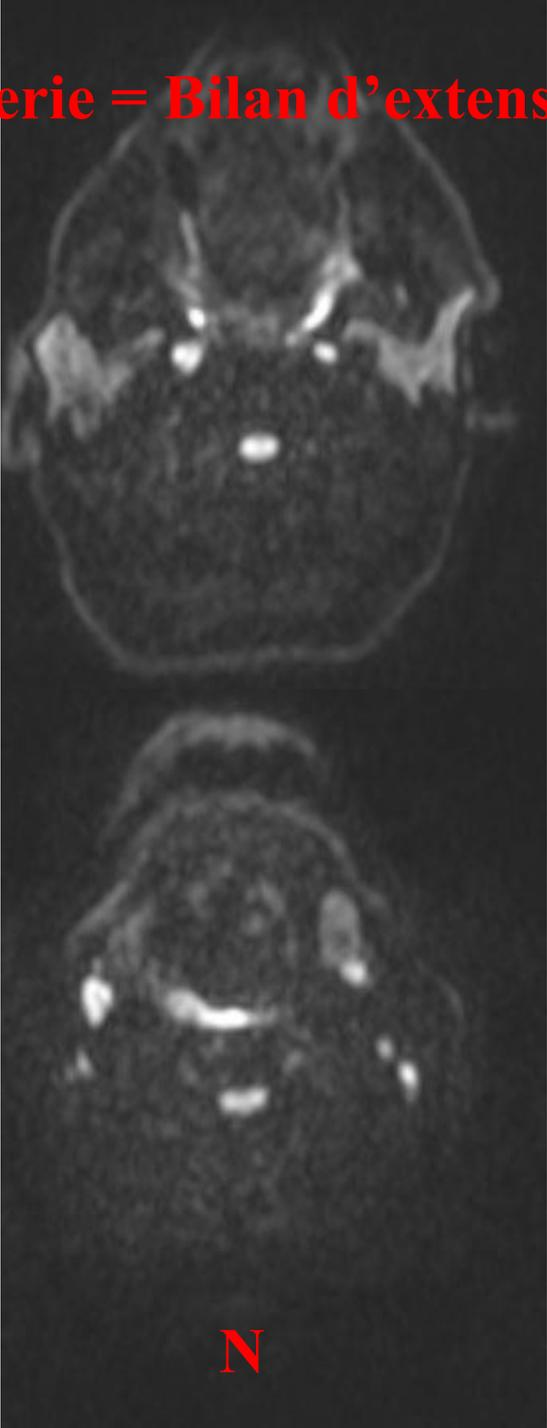

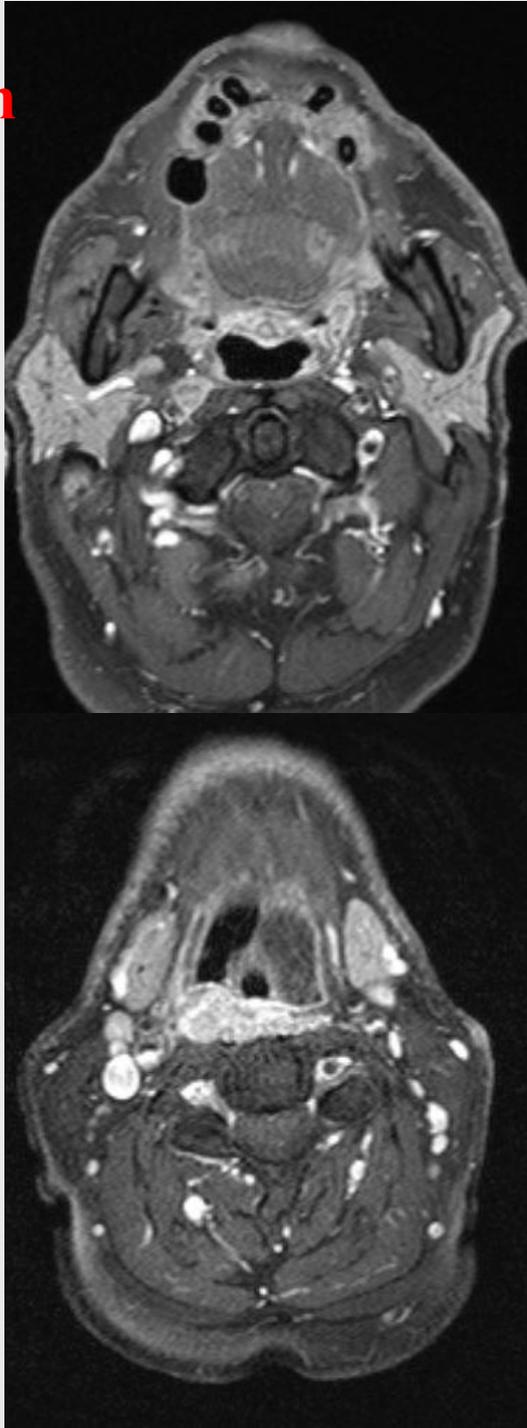

Imagerie = Bilan d'extension

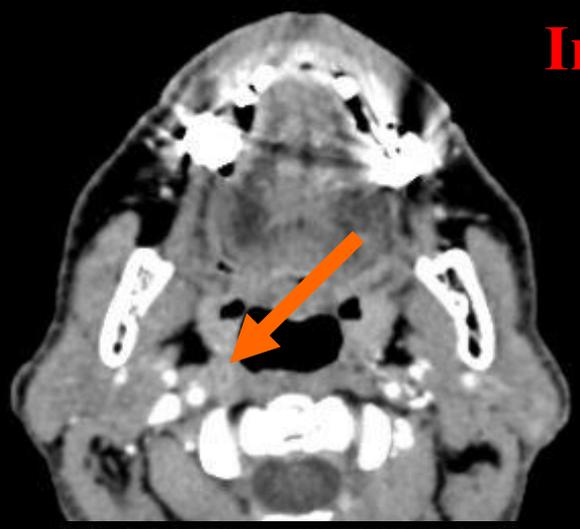

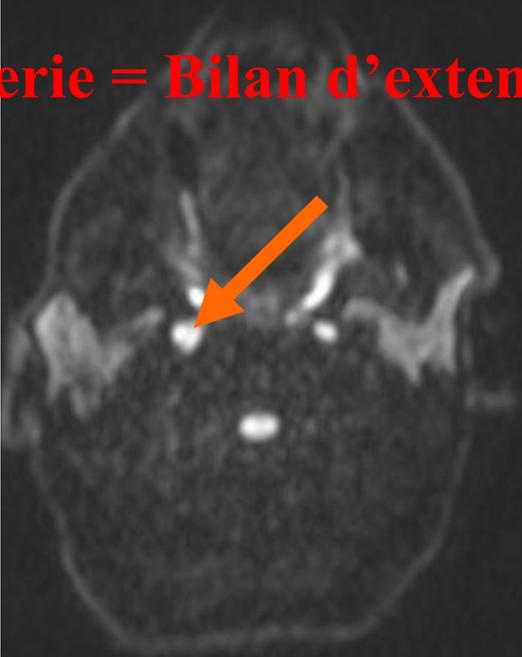

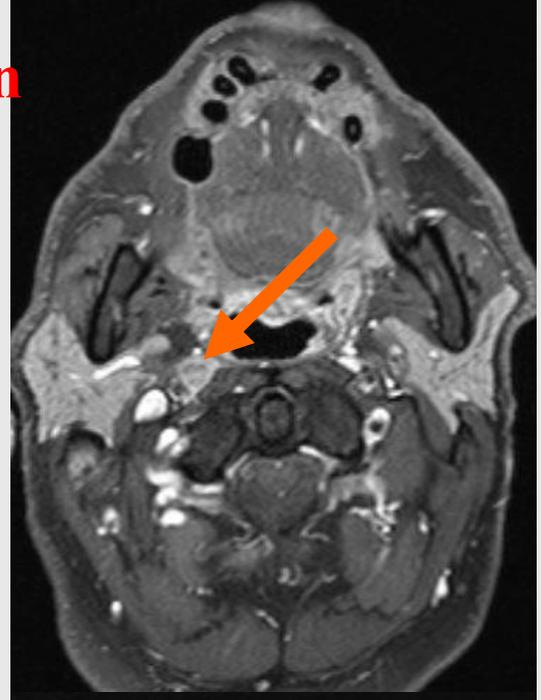

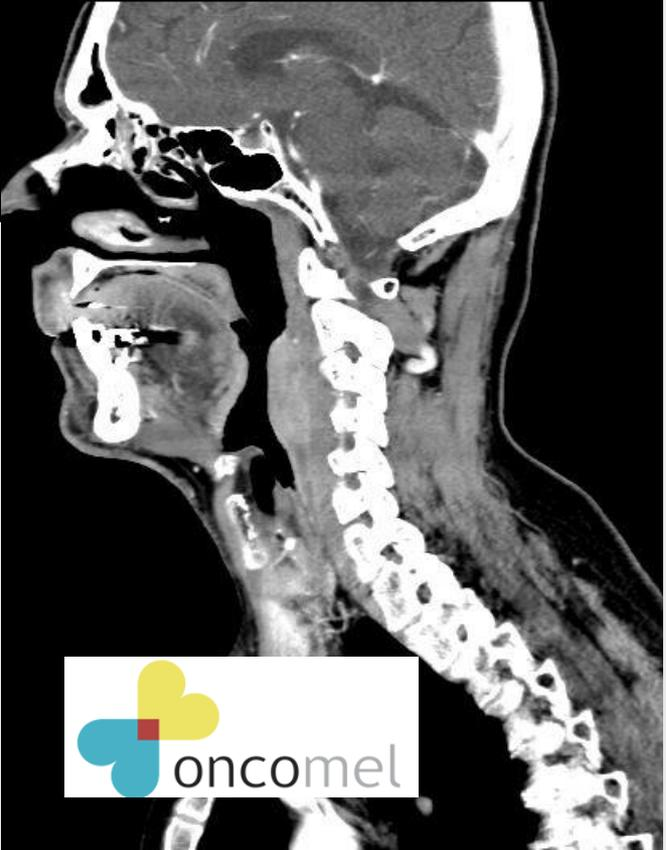

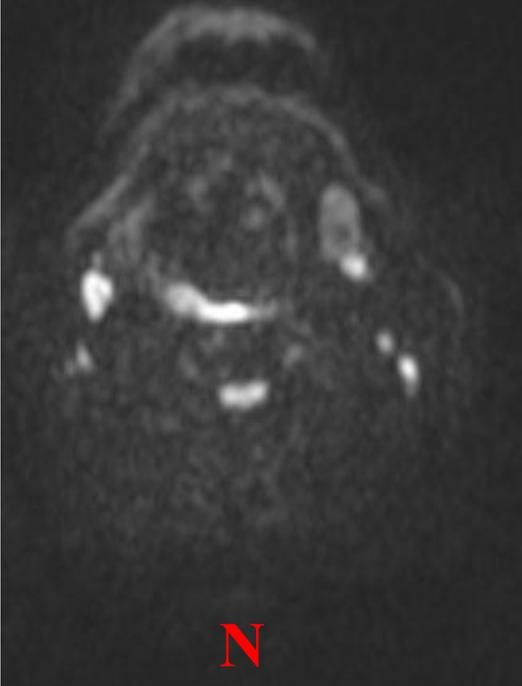

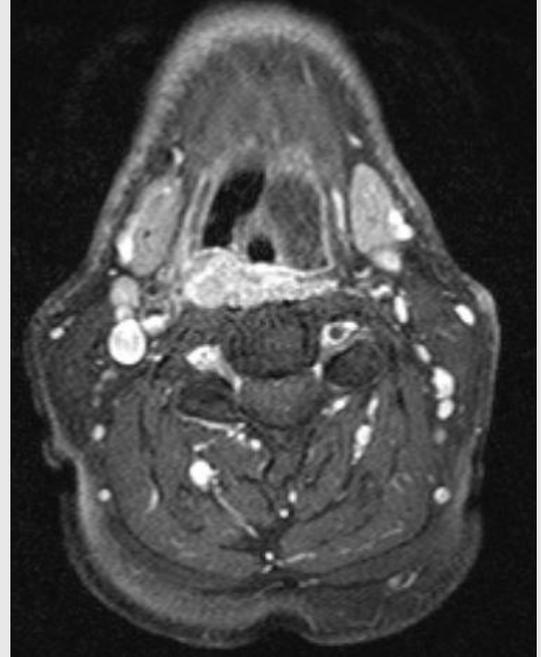

Imagerie = Bilan d'extension

Étude complémentaire

Thoracique

Imagerie = Suivi thérapeutique



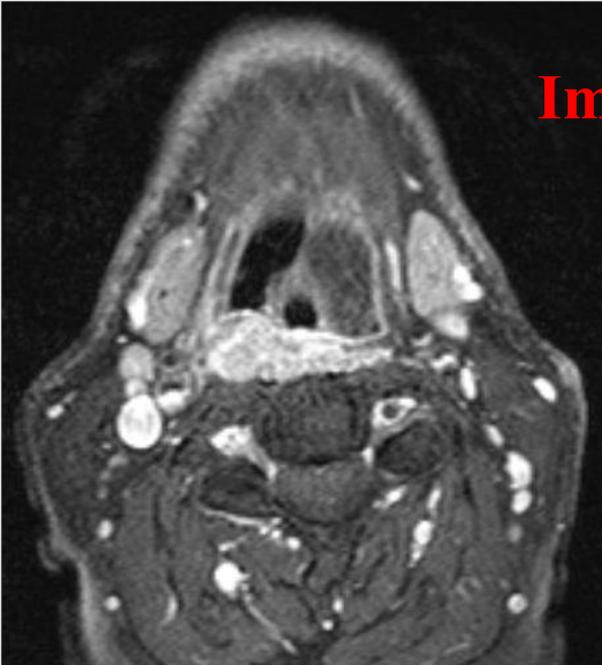

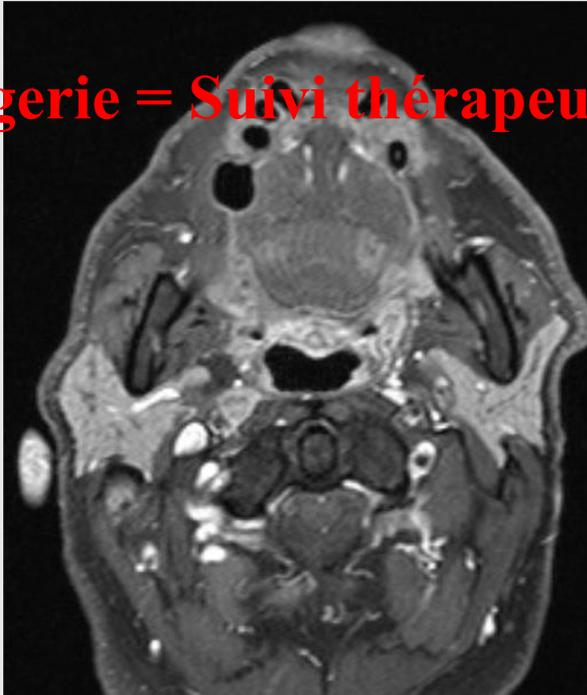

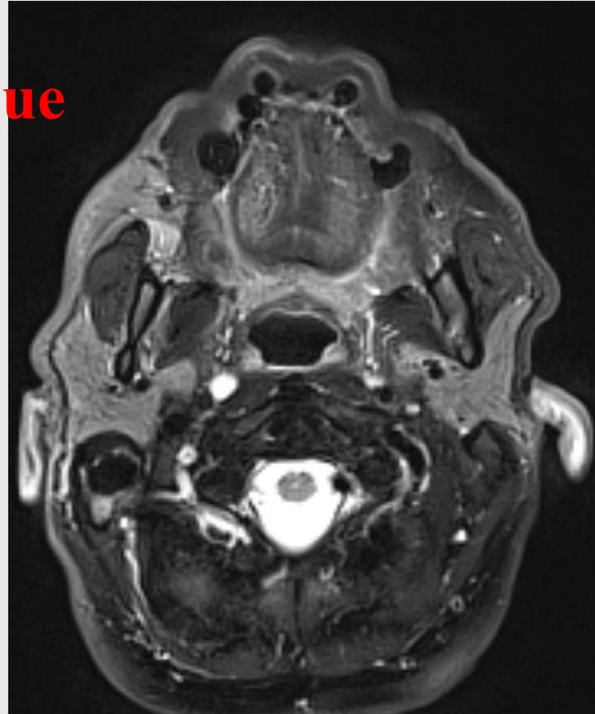

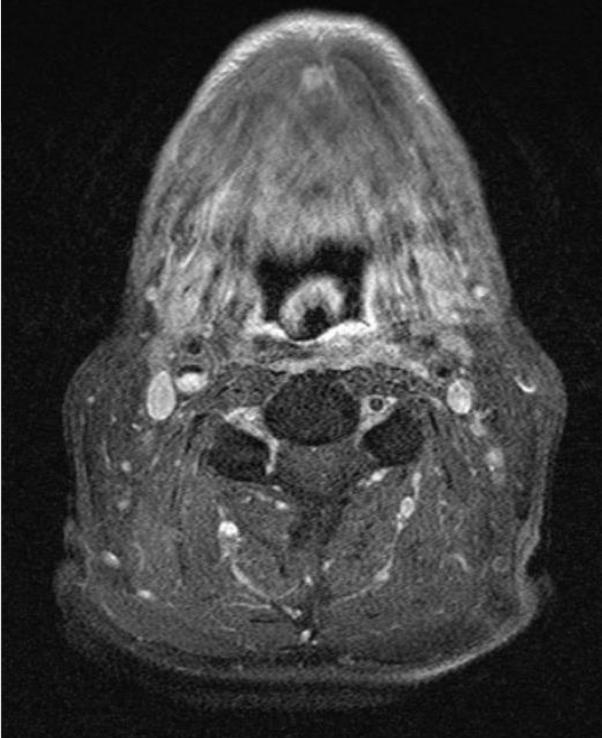

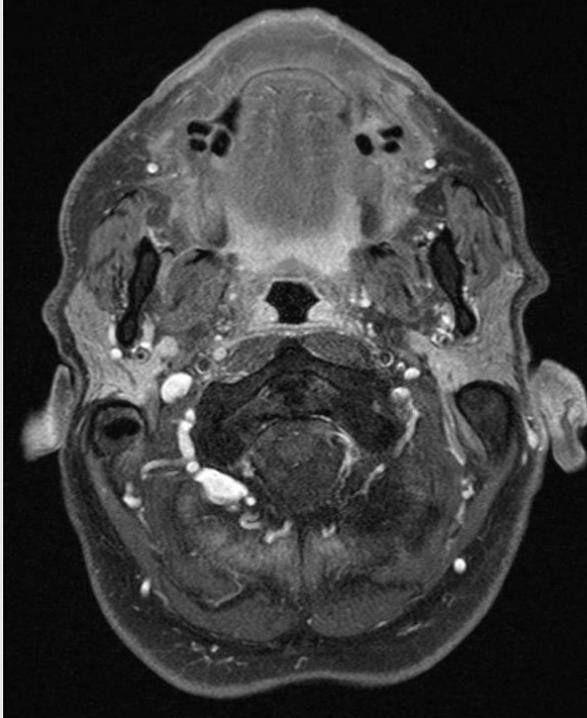

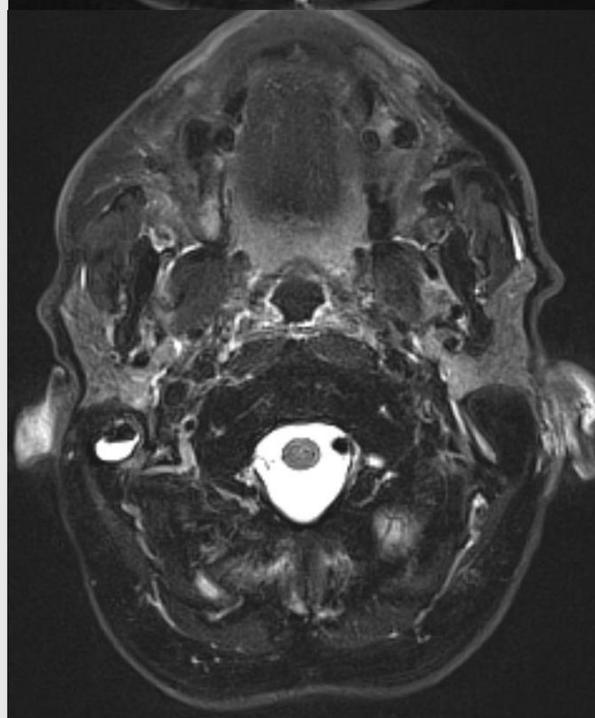

Imagerie = Suivi thérapeutique



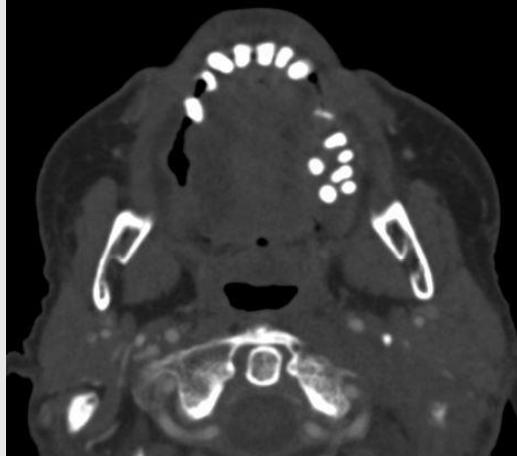

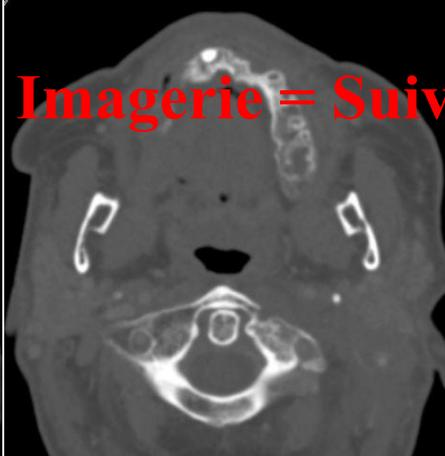

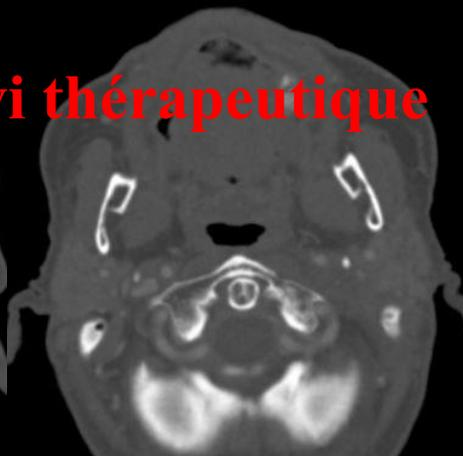

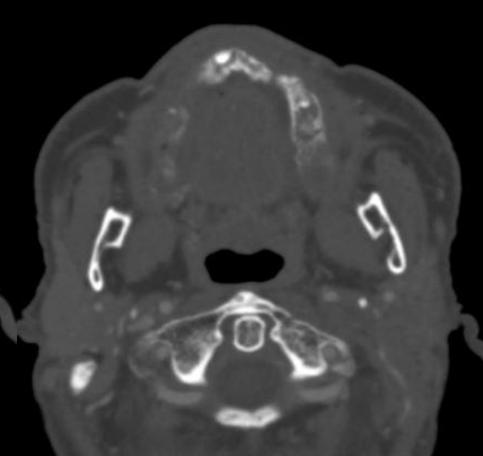

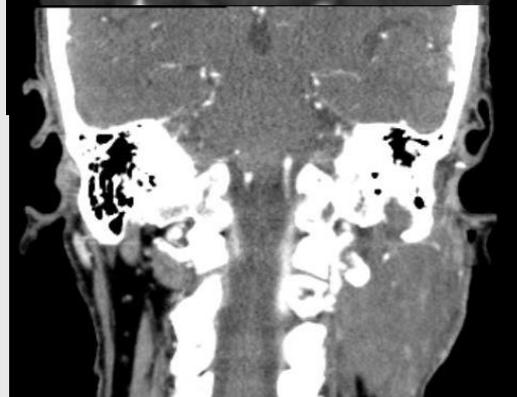

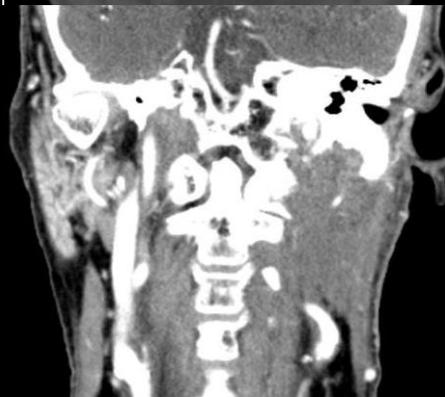

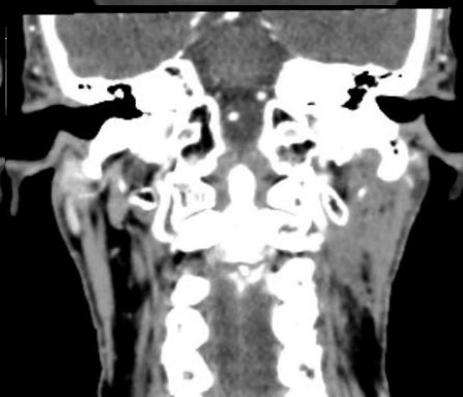

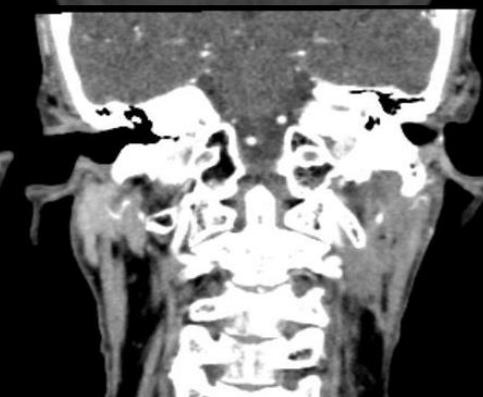

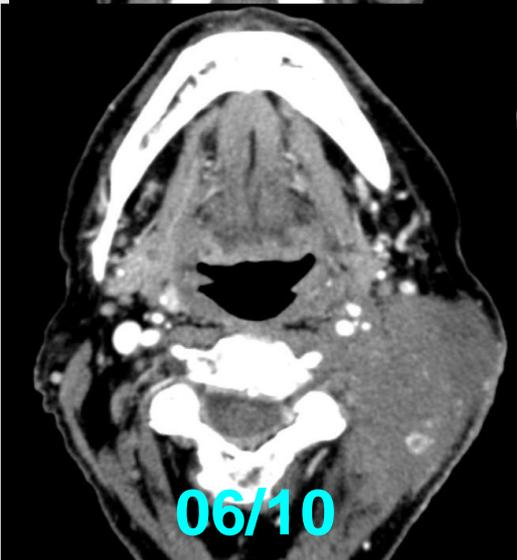

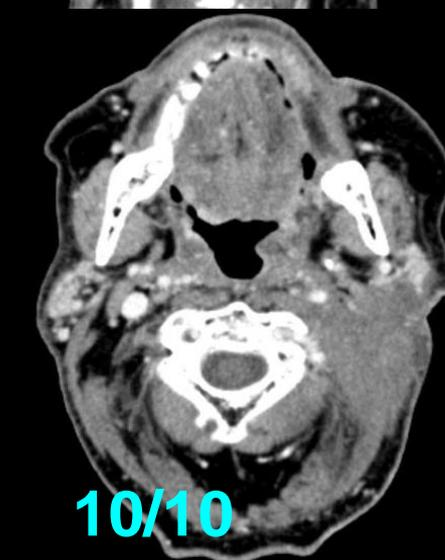

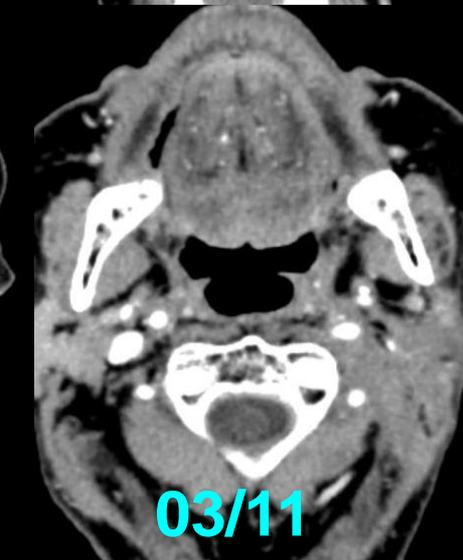

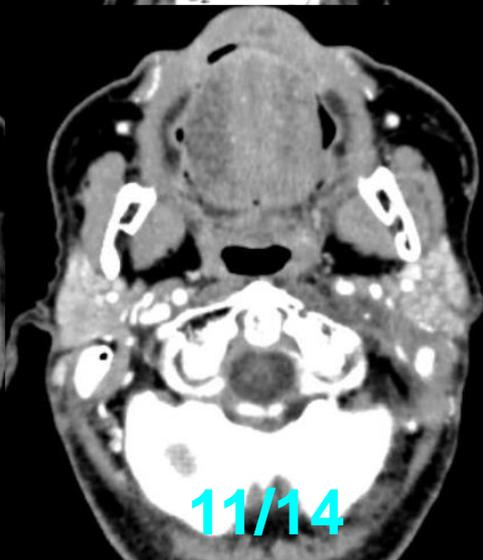

Imagerie = Suivi thérapeutique



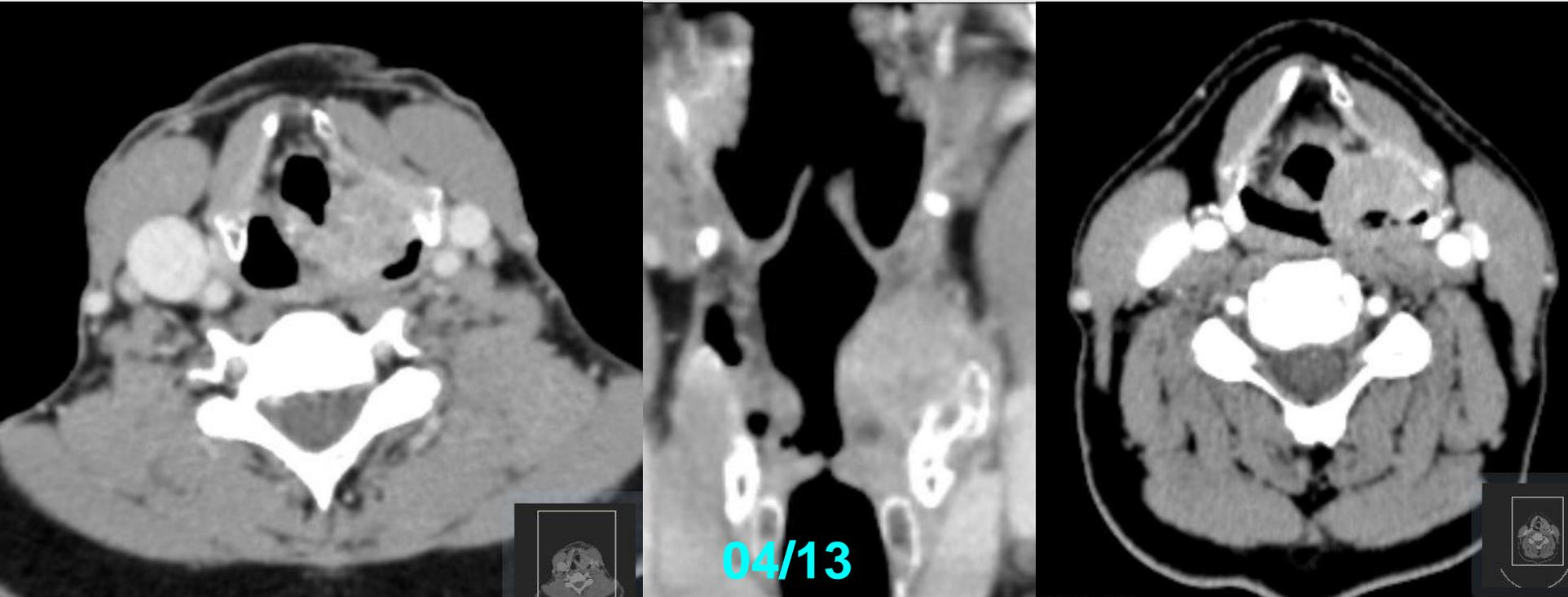

Imagerie = Suivi thérapeutique



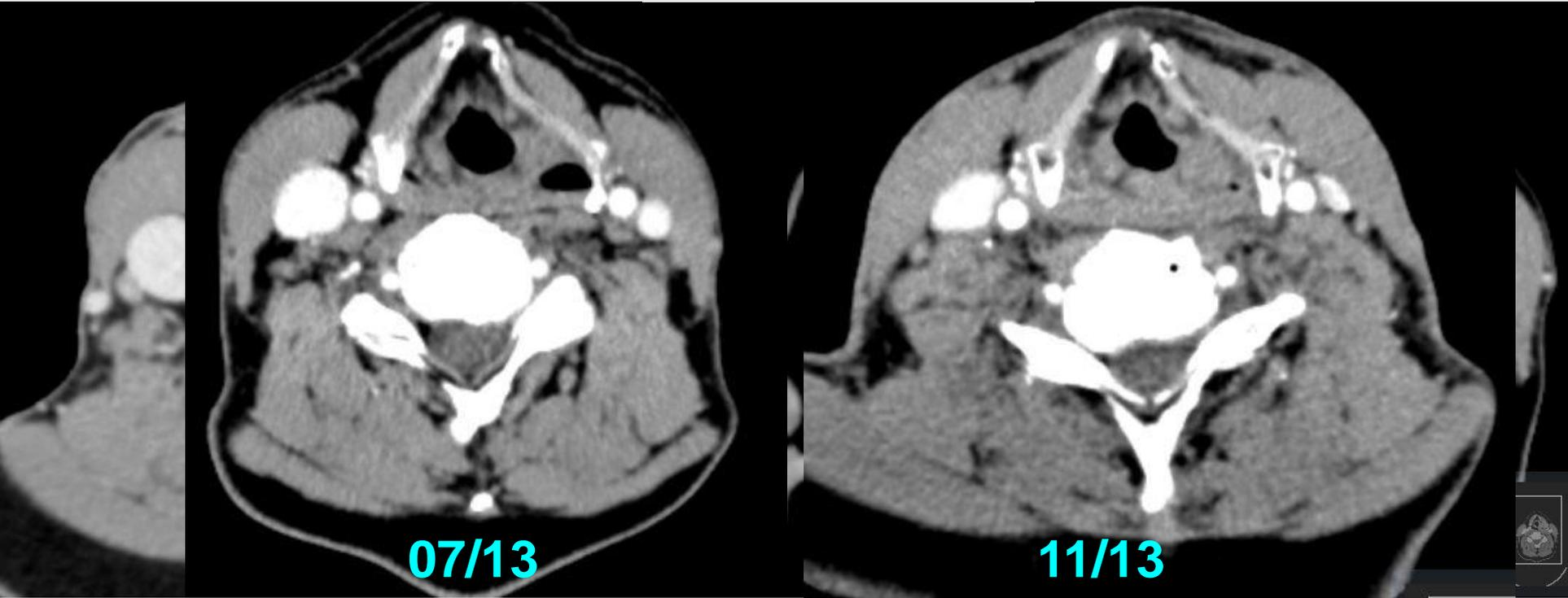

Imagerie = Suivi thérapeutique



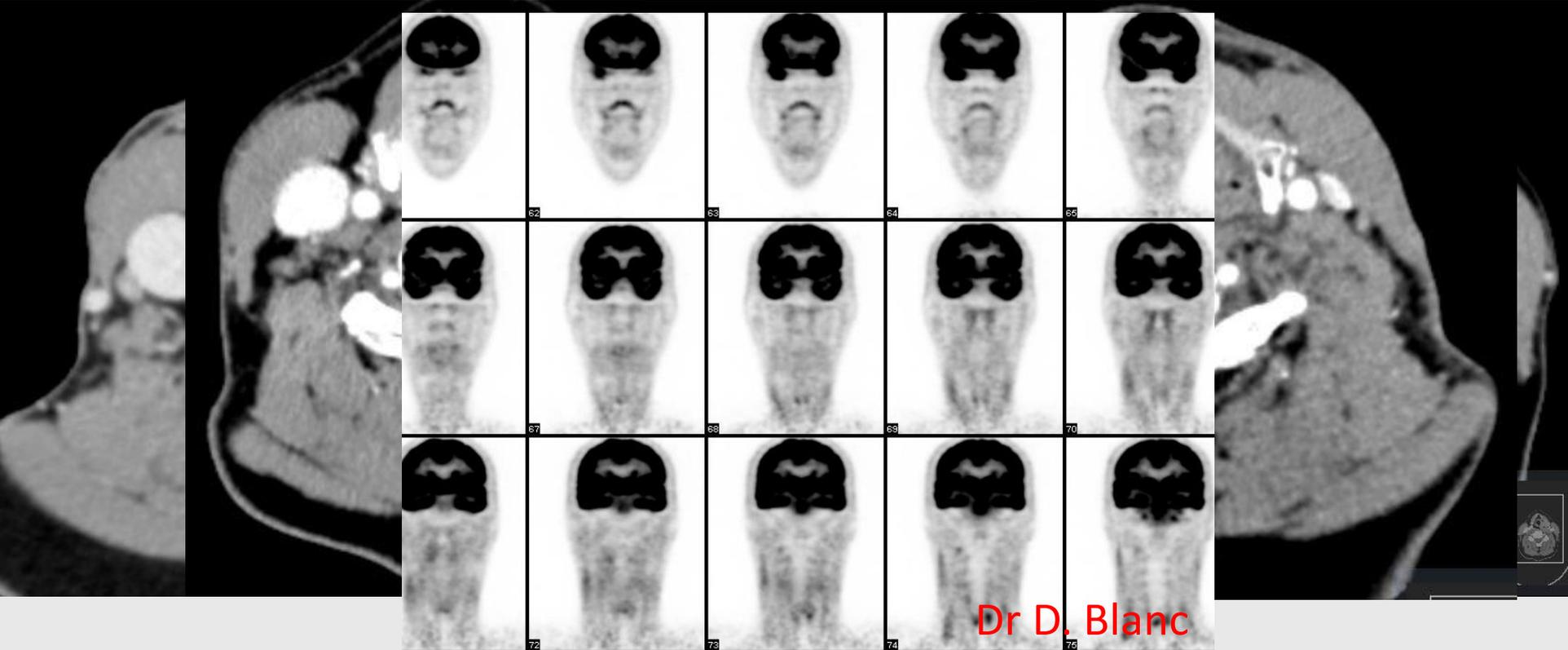

Imagerie = Suivi thérapeutique



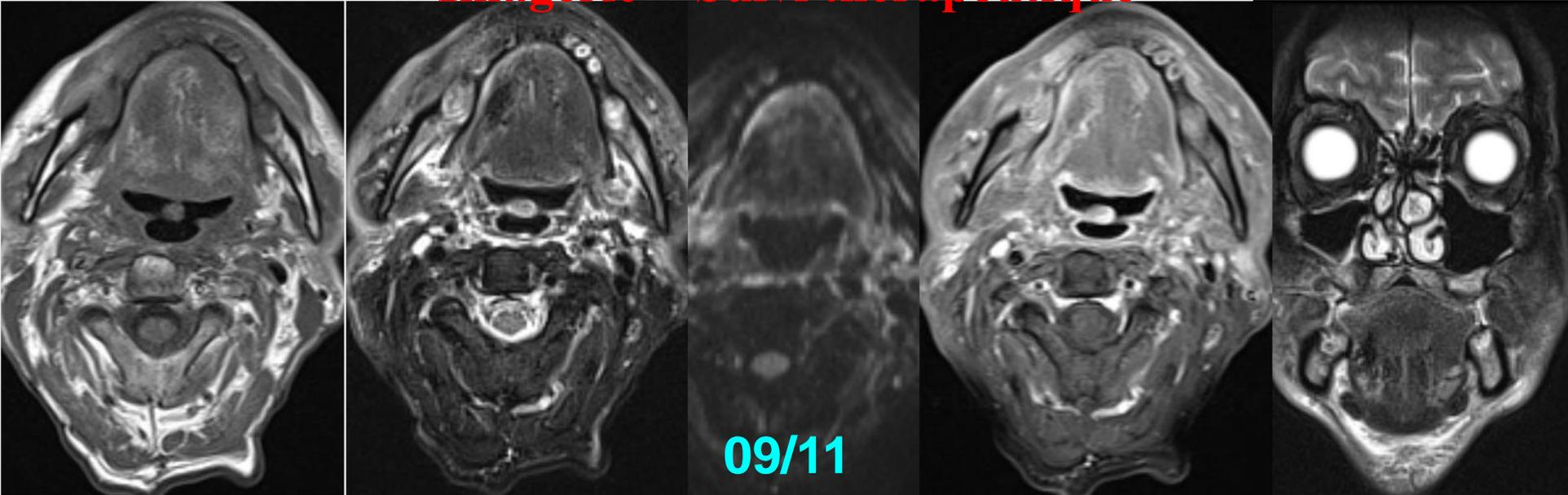

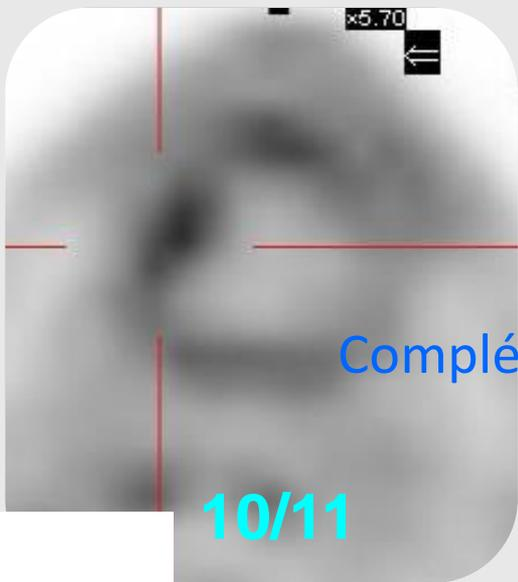

Complémentarité avec TEP Scan



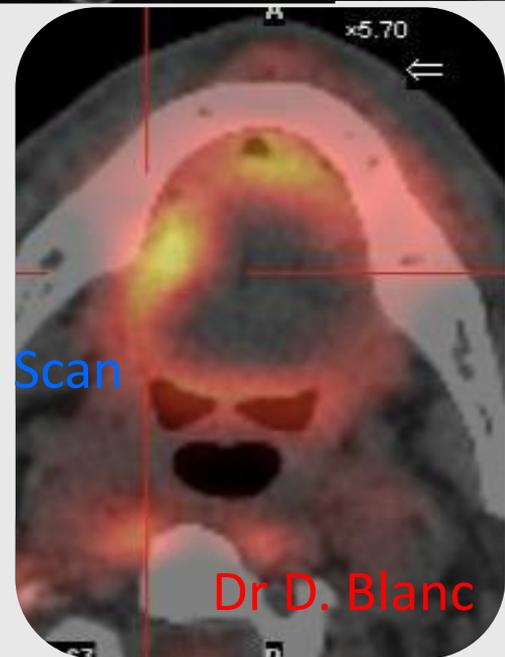

Imagerie = Suivi thérapeutique



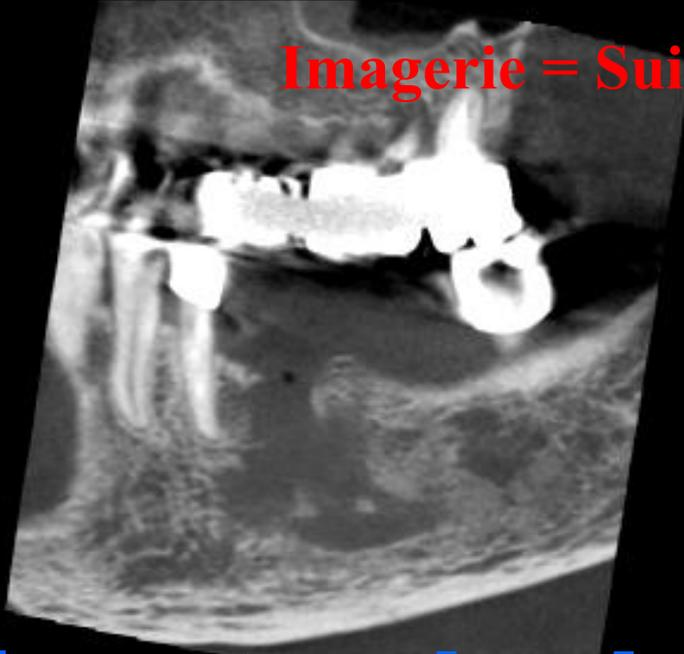

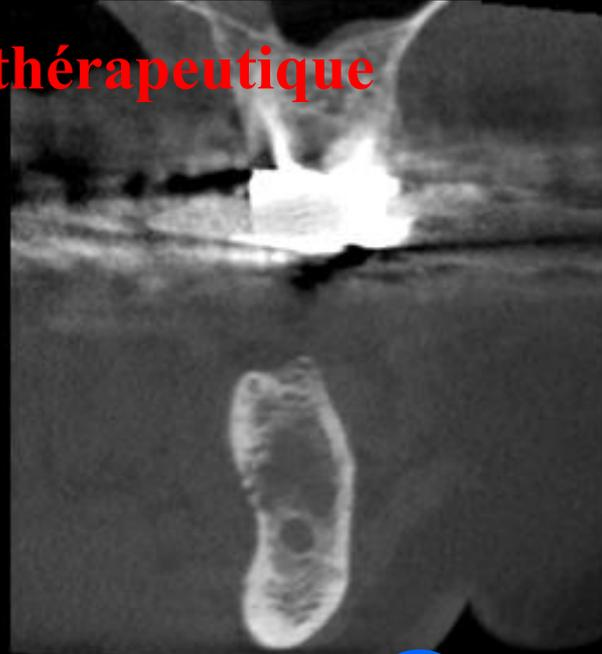

ouvelles techniques... Cone Be

